

The Value of Cervical Node Features in Predicting Long-Term Survival of Nasopharyngeal Carcinoma in the Intensity-Modulated Radiotherapy Era

Yun-Ming Tian¹Lei Zeng²Yu-Hong Lan¹Xia Yuan³Li Bai^{1,*}Fei Han^{4,*}

¹Department of Radiation Oncology, Huizhou Central People's Hospital, Huizhou, Guangdong, People's Republic of China; ²Department of Medical Oncology, The Second Affiliated Hospital of Nanchang University, Nanchang, Jiangxi, People's Republic of China;

³Department of Medical Oncology, Huizhou Central People's Hospital, Huizhou, Guangdong, People's Republic of China; ⁴Department of Radiation Oncology, Sun Yat-Sen University Cancer Centre; State Key Laboratory of Oncology in South China; Collaborative Innovation Centre for Cancer Medicine, Guangdong, People's Republic of China

*These authors contributed equally to this work

Objective: To investigate the prognostic value of cervical node features in patients with nasopharyngeal carcinoma (NPC) treated with intensity-modulated radiotherapy (IMRT) and build a prognostic nomogram to predict the long-term survival.

Methods: In this study, 1752 patients after IMRT from 2008 to 2011 were recruited. The clinical and laboratory characteristics and the nodal features including the nodal number, maximum dimension diameter, extranodal extension (ENE), and cervical node necrosis (CNN) were retrospective analyzed. Univariate Cox and multivariate proportional hazard regression models were used to test the prognostic value of nodal features. Prognostic nomograms were established to predict survival.

Results: The 10-year distant metastases-free survival (DMFS) and disease-specific survival (DSS) rates were 86.5% and 80.8%, respectively. Multivariate analysis showed that age, sex, lactate dehydrogenase (LDH), CNN, ENE, T stage, and N stage were independent factors for DSS. Two nomograms—nomogram A (without nodal features) and nomogram B (with nodal features)—were built. The calibration curve for the probability of DSS showed good agreement between prediction by nomogram and the actual observation. The C-index of nomogram B was higher than that for nomogram A in predicting DSS (0.708 vs 0.676, $P < 0.01$).

Conclusion: The nodal features including ENE and CNN were negative prognostic factors for NPC, and the prognostic nomogram incorporating the nodal features was more accurate in predicting survival than the nomogram without nodal features.

Keywords: nodal features, extranodal extension, nodal necrosis, nasopharyngeal carcinoma, prognostic value

Introduction

Nasopharyngeal carcinoma (NPC) is a unique head and neck malignancy with a distinct pattern of geographical distribution, which is commonly seen in Southeast Asians.^{1,2} Because the nasopharynx has an abundant lymphatic drainage system, 80–90% patients with NPC show cervical node metastasis as detected by magnetic resonance imaging (MRI) or computed tomography (CT).^{3,4} Furthermore, cervical node metastasis is one of the most valuable prognostic factors to predict the high rate of distant metastasis and poor survival and is a critical component of the TNM staging system.⁵ However, in the NPC staging system, the N-classification is mainly determined by size, level, and laterality of the cervical node, while the other potential valuable features are not included.

Correspondence: Li Bai
Department of Radiation Oncology, Hui Zhou Municipal Central Hospital, No. 41 Eling North Road, Huizhou, Guangdong, People's Republic of China
Email bailiuhizhou@126.com

Fei Han
Department of Radiation Oncology, Sun Yat-Sen University Cancer Center, No. 651 Dongfeng East Road, Guangzhou, People's Republic of China
Email hanfeisysucc@126.com

Accurate and comprehensive assessment of the metastatic cervical node is helpful to predict prognosis and evaluate individual treatment options in NPC patients. Recent studies have suggested that nodal features including extranodal extension (ENE) and number of nodes are strong prognostic factors of poor outcome in patients with head and neck squamous cell carcinoma (HNSCC) and were included in the 8th edition of American Joint Committee on Cancer (AJCC) staging system.^{6–9} However, the value of these nodal features in predicting long-term survival in patients with NPC in the intensity-modulated radiation therapy (IMRT) era is relatively limited, and some of the published results are inconsistent.^{10–13}

This study was conducted to evaluate the prognostic value of the radiologic features of metastatic neck nodes in IMRT-treated NPC patients. A prognostic nomogram with the radiologic features was built to select patients with a high risk of treatment failure.

Methods and Materials

Materials

We retrospectively reviewed patients with non-metastatic NPC between January 2008 and December 2011, and the inclusion criteria were as follows: (1) pathologically proven NPC, (2) cervical lymph node metastases (N+), (3) complete imaging and clinical data, and (4) full-course IMRT. Eventually, 1753 NPC patients were enrolled in this study. All patients underwent contrast-enhanced MRI of the nasopharynx and neck for the staging evaluation; CT and single-photon emission CT (SPECT) were used to exclude distant metastasis. Positron emission tomography (PET-CT) was also recommended when clinically indicated. Patients were re-staged according to the 7th edition AJCC staging system.

The study was conducted in accordance with the tenets of the Helsinki declaration and was approved by the institutional ethics committee of Sun Yat-sen University Cancer Center. Written informed consent was obtained from all participants. All protocols were performed in accordance with the relevant guidelines and regulations.

MRI Image Acquisition

MRI was performed with a 1.5-T or 3.0-T system (SignaCV/i, General Electric Healthcare) in all patients before treatment. The scanning area ranged from the suprasellar cistern to the superior border of the thoracic cage. Fast spin-echo (FSE) T1-weighted images (T1WI) on the axial, sagittal, and coronal planes and axial FSE T2-

weighted images (T2WI) were obtained before injection of contrast material. After intravenous injection of gadopentetate dimeglumine (Gd-DTPA, 0.1 mmol/kg body weight), axial and sagittal T1-weighted spin-echo and coronal T1-weighted fat-suppressed spin-echo images were sequentially obtained. The parameters for the T1WI and T2WI scans were TR=500–600 ms and TE=10–20 ms, and TR=4000–6000 ms and TE=95–110 ms, respectively. The thickness of the MRI layers was 5 mm for the axial sequences and 2 mm for the coronal or sagittal sequences, with a 1-mm intersection gap.

MRI Assessment for Metastatic Neck Nodes

Metastatic Neck Nodes

The MRI was interpreted by two radiation oncologists specialized in NPC with more than 10 years' experience. Any disagreements were resolved by consensus with the team. The main MRI-based diagnostic criteria for the metastatic neck nodes were (1) retropharyngeal lymph nodes with a minimal axial diameter of 5 mm and other cervical lymph nodes with a minimal axial diameter of 10 mm; (2) groups of ≥ 3 lymph nodes in the same area with a minimal axial diameter of 8 mm; and (3) lymph nodes of any size with ENE or central necrosis or enhancing rim.^{14,15} Besides the N classification, other radiologic features including the maximal diameter, number, ENE, and nodal necrosis were recorded.

Cervical Nodal Necrosis (CNN)

The criteria for CNN were a focal area of high signal intensity on T2WI or low signal intensity on T1WI and non-enhancement on contrast-enhanced T1WI (Figure 1).

Radiologic Extranodal Extension (rENE)

The criteria for rENE on MRI were an unequivocal ill-defined border, mainly including the loss of sharp plane between the nodal capsule and the surrounding fat and the infiltration into surrounding structures (Figure 1).

Radiotherapy and Chemotherapy

All patients were treated with the full course of IMRT. The target volume included gross tumor volume in the nasopharynx (GTV-nx) and in the involved cervical lymph nodes (GTV-nd) and the high- and low-risk clinical target volume (CTV1 and CTV2, respectively). A detailed description of IMRT including the delineation and prescription dose has been previously reported.¹⁶

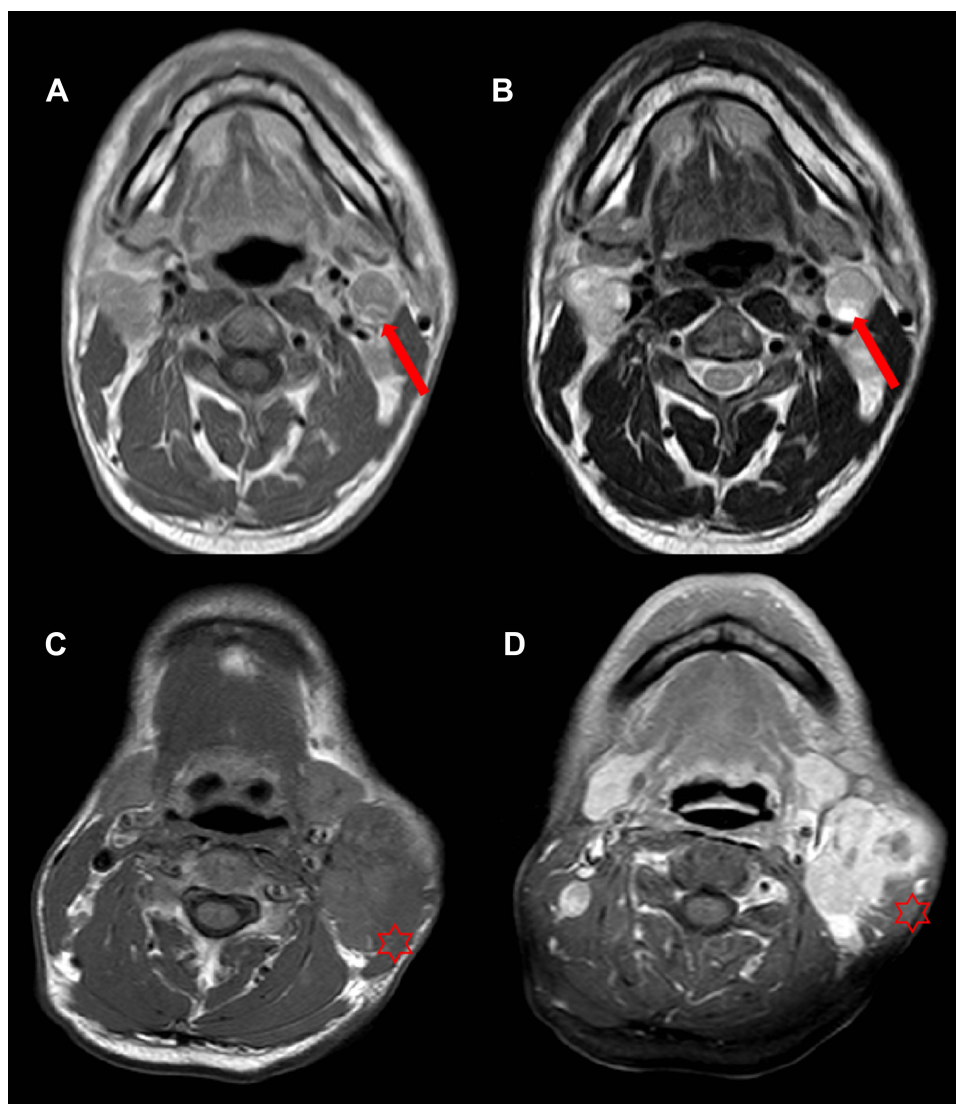

Figure 1 Representative MRI results illustrating the cervical nodal necrosis (CNN) and extranodal extension (ENE) in two patients with NPC. (A) Axial T1WI and (B) Axial T2WI in a 41-year-old man with CNN (arrows); (C) Axial T1WI and (D) contrast-enhanced T1WI in a 45-year-old man with ENE infiltrating the adjacent muscle (stars).

According to the institutional guidelines in the center, concurrent chemoradiotherapy (CCRT) was the main treatment for stage II–IVa/b disease; induction chemotherapy (IC) or adjuvant chemotherapy (AC) was also administered in patients with more advanced or bulky disease. Of the 1752 patients, 260 were treated with radiotherapy alone and 1492 patients received a combination of chemoradiotherapy modalities including CCRT alone (n=647), IC+CCRT (n=478), IC alone (n=271), CCRT+AC (n=65), and other modalities of chemotherapy (n=31).

Follow-Up and Statistical Analysis

After the completion of treatment, patients were followed-up every 3 months during the first 2 years, every 6 months in 3–5 years, and yearly thereafter until death.

All statistical analyses were performed using SPSS software (version 19, IBM Corporation, Armonk, NY USA). ROC curve was performed to determine the cut-off point for the continuous variables including age, maximal diameter and number of node. The Kaplan–Meier method was used to calculate the rates of local recurrence-free survival (LRFS), regional recurrence-free survival

(RRFS), distant metastasis-free survival (DMFS), progression-free survival (PFS), overall survival (OS), and disease-specific survival (DSS). The Log rank test was used to compare the survival curves. Multivariate analysis with Cox proportional hazards model was performed to test for independent prognostic factors. All statistical tests were two-sided, and $P < 0.05$ was considered to indicate statistical significance.

The nomogram was built based on the results of multivariate analysis using the package of RMS in R version 3.6.1. The final prediction model was built using a backward step-down selection process with the Akaike information criterion. The performance of the nomogram was evaluated by concordance index (C-index) and assessed by comparing nomogram-predicted versus observed Kaplan–Meier estimates of survival probability.^{17,18} A comparison between nomogram A (without ENE or CNN) and nomogram B (with ENE and CNN) was performed with the `rcorr.cens` function in the R Hmisc package and evaluated by the C-index. The accuracy of prognosis prediction was evaluated by the C-index value.

Results

Patient Characteristics

The median age for the cohort was 44 years (range, 13–76 years), with a male:female ratio of 2.7:1. The median maximal axial diameter was 19 mm (range, 5–89 mm). The number of patients with N1, N2, and N3 were 837, 597, and 315, respectively. Furthermore, 768 patients had CNN, and 825 patients had ENE. The patient details are presented in Table 1.

Survival and Pattern of Failure

The median follow-up for the whole cohort was 124 months, and 72 patients (4%) were lost to follow-up after 3–91 months. By the last follow-up date, distant metastasis occurred in 245 patients (13.9%) and was the most common pattern of failure. Among patients with distant metastasis, 156 had single-organ metastasis and 65 had multiple-organ metastasis. The bone was the most common metastatic site, followed by the lung and the liver. The 10-year DMFS rate was 86.5%.

A total of 161 patients developed local and/or regional failure; of these, 119, 38, and four patients had local failure only, regional failure only, and both, respectively. The

10-year LRFS, RRFS, and PFS rates were 92.6%, 97.4%, and 78.6%, respectively.

A total of 347 patients died. Among these, 188 patients (188/347, 54.2%) died from distant metastasis, 104 (104/347, 29.9%) died from the local and/or regional failure, 14 (14/347, 4.0%) died from radiation-related complications, 18 (18/347, 5.2%) died from other malignant tumors, eight (8/347, 2.3%) died from the internal medication, and 15 (15/347, 4.3%) died of unknown causes. The 10-year OS and DSS rates were 79.8% and 80.8%. The details are presented in Table 2.

Univariate and Multivariate Analysis

The results of univariate analysis showed that LDH, nodal number, CNN, rENE, T stage, and clinical stage were identified as significant prognostic factors for LRFS, DMFS, PFS, and DSS, while N stage was also identified as a significant prognostic factor for DMFS, PFS, and DSS (Table 1).

Consistent with the results of our univariate analysis, the multivariate analysis also showed that CNN, rENE, T stage, and N stage were significant prognostic factors for DMFS, PFS, and DSS. However, the clinical stage and nodal number were not independent prognostic factors. The 10-year DSS, DMFS, and PFS for patients with CNN were poorer than those for patients without CNN, with 70.8% vs 88.6%, 80.8% vs 91.9%, 68.7% vs 86.2% (Figure 2). The 10-year DSS, DMFS, and PFS for patients with rENE were also significantly poorer than those for patients without rENE, with 71.7% vs 86.7%, 79.8% vs 90.1%, 70.1% vs 86.0% (Figure 3).

The factors of T stage, LDH, and CNN were associated with LRFS, and the N stage and CNN were associated with RRFS. The details of the multivariate analysis are shown in Table 3.

Establishment of Nomogram Models for DSS, with or Without Nodal Features

First, we built a nomogram (Nomogram A) to predict the 5- and 10-year DSS rate only, based on independent prognostic factors of age, sex, LDH, T stage, and N stage. Then, with the combinations of ENE and CNN, a new nomogram—nomogram B—was built to predict the 5- and 10-year DSS rate. Each variable had a corresponding score according to the point scale, and the total score was achieved by calculating the score of each variable. Next, by mapping the total score on the probability scale, the 5-

Table I Characteristics of 1752 Patients and Univariate Analysis

Characteristics	No.	10y-LRFS (%)	P value	10y-DMFS (%)	P value	10y-DSS (%)	P value
Gender,							
Male	1279	93.8	0.13	85.8	0.01	78.7	<0.01
Female	473	90.7		91.7		86.2	
Age (year)							
<55y	881	92.8	0.15	88.5	0.60	82.5	0.01
≥55y	871	91.6		86.8		73.4	
LDH(year)							
≤245	1634	92.0	0.02	88.3	<0.01	82.0	<0.01
>245	107	83.1		74.5		61.9	
Maximal diameter (cm)							
≤2.5	1188	92.1	0.85	89.4	<0.01	83.4	<0.01
>2.5	564	91.6		81.5		72.8	
Number of node							
≤3	937	93.4	0.03	91.3	<0.01	86.0	<0.01
>3	915	88.3		80.0		70.9	
CNN							
Yes	768	88.7	0.01	80.8	<0.01	70.8	<0.01
No	984	93.6		91.9		88.6	
ENE							
Yes	825	89.4	0.02	79.8	<0.01	71.7	<0.01
No	927	93.5		90.1		86.7	
T stage							
T1	92	98.8	<0.01	95.6	<0.01	95.6	<0.01
T2	430	93.9		93.5		87.4	
T3	872	93.7		86.4		80.8	
T4	358	81.3		80.0		68.4	
N stage							
N1	837	93.4	0.91	92.2	<0.01	86.9	<0.01
N2	597	92.5		87.9		81.0	
N3	315	91.4		71.8		63.7	
Clinical stage							
II	264	94.9	<0.01	96.4	<0.01	93.0	<0.01
III	852	94.6		90.5		85.5	
IVa+b	836	85.7		78.1		69.1	
Chemotherapy							
Yes	1492	92.7	0.76	86.5	<0.01	70.9	0.07
No	260	91.3		92.1		79.5	

Table 2 Failure Patterns in Nasopharyngeal Carcinoma (NPC) Patients

Failure Pattern	ENE(+)(No.)	ENE(-)(No.)	P value	CNN(+)(No.)	CNN(-)(No.)	P value
Local-regional failure						
Local only	66	53		62	57	
Regional only	30	8		27	11	
Local+regional	2	2		3	1	
Total	98	63	0.02	92	69	0.04
Distant metastasis						
Bone only	43	22		53	12	
Lung only	30	20		31	19	
Liver only	26	9		22	13	
Other single organ	5	3		6	2	
Multiple organs	47	16		52	11	
Total	151	70	<0.01	164	57	<0.01
Cause of death						
Distant metastasis	140	53		136	57	
Local/regional failure	55	44		58	41	
Complications	8	6		10	4	
Other cancers	10	8		12	6	
Internal medication	6	2		7	1	
Unknown	10	5		12	3	
Total	229	118	<0.01	232	115	<0.01

and 10-year DSS rate probabilities could be estimated (Figure 4).

A calibration curve showed good agreement between prediction and observation in the probability of 5- and 10-year DSS. In Figure 5, the y-axes represent the observed DSS estimated by the Kaplan–Meier method, the x-axes represent the predicted DSS calculated by the nomogram, and the solid lines represent the ideal reference line for which predicted survival corresponds with the actual DSS. The C-index of nomogram B was 0.708 (95% CI: 0.681–0.733), which was

higher than the C-index of nomogram A (0.676, 95% CI: 0.649–0.703). These results showed that nomogram B displayed better accuracy in predicting recurrence than nomogram A.

Discussion

With the common application of IMRT in patients with NPC, the high rate of local control and reduced complications has been reported in several studies.^{16,19} In our previous study, the 10-year LRFS rate for patients treated

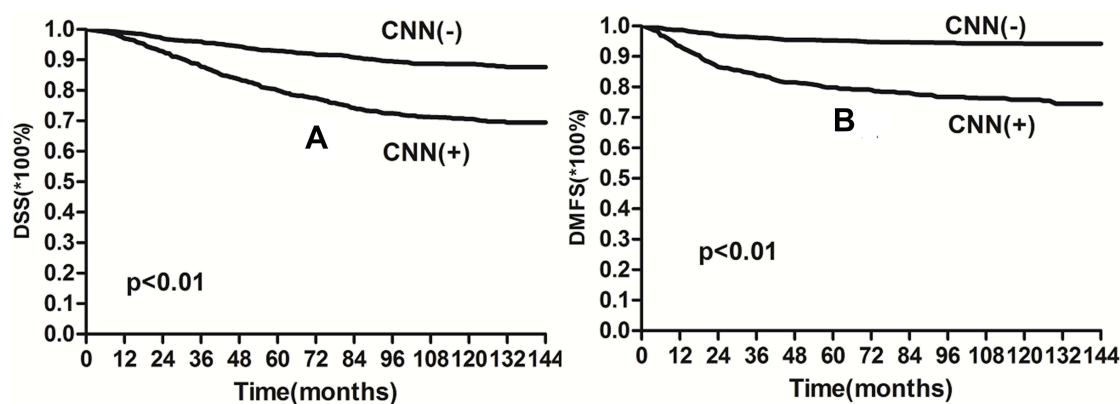

**Figure 2** Kaplan–Meier curves showing (A) DSS and (B) DMFS for the CNN and non-CNN groups.

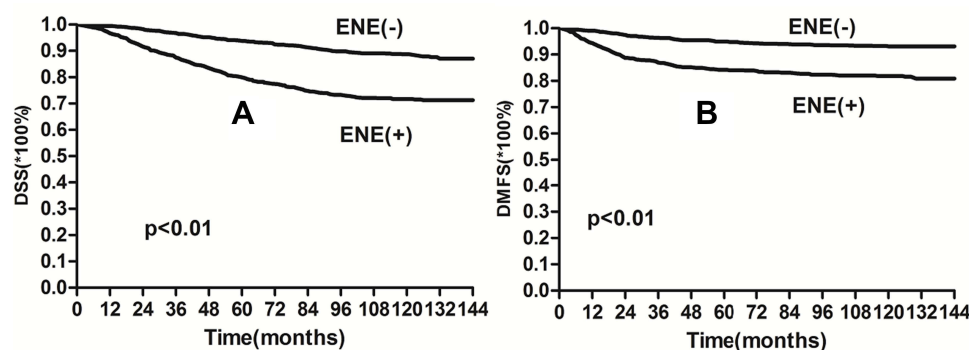

Figure 3 Kaplan–Meier curves showing (A) DSS and (B) DMFS for the ENE and non-ENE groups.

with IMRT was up to 92%, significantly higher than those in the era of conventional RT.²⁰ However, the incidence of distant metastasis was still 15–20% and becoming the most common cause of treatment failure. The neck nodal metastasis was shown to be the most important determinant of distant metastasis and poor survival. Therefore, the comprehensive evaluations of nodal morphological features might well help to select patients with high risk of treatment failure. However, the AJCC N-classification of nodal disease was only based on the metastasis size, laterality, and level; other nodal features associated with treatment failure were not evaluated. In the present study, we found that nodal features such as ENE and CNN were also associated with poor survival and high risk of distant metastasis. The nomogram that included the factors of nodal features showed better accuracy in predicting survival than the nomogram without nodal features.

Extranodal extension has been shown to be an overexpression of some factors that contribute to disease progression, such as matrix metalloproteinases and epidermal growth factor receptor gene (*EGFR*).²¹ Extranodal extension has always been associated with a high incidence of distant metastasis, and it is therefore considered a critical parameter in upstaging the N classification in the new AJCC TNM stage system (8th edition, 2017) for non-viral-related head and neck cancers.¹⁰ Furthermore, ENE after surgery is an important indicator of intensive post-operative chemotherapy for patients with HNSCC, given the high risk of distant metastasis. In the study related to 266 patients with tongue cancer, the 5-year OS rates were 75%, 50%, and 30% for patients with N(-), N(+) with ENE(-), and N(+) with ENE(+) ($p<0.01$). The incidence of distant metastasis for patients with N(+) with ENE(+) was up to 52%.⁷ In the study of 258 patients with HNSCC, the 3-year OS and DMFS rates for patients

with rENE(+) were only 64.3% and 72.3% ($p<0.01$), respectively, significantly lower than the rates of 82.8% and 90.6%, respectively, in patients with rENE(-).⁶ For the surgery is not the primary treatment and no surgical specimen is available, the studies related to the prognostic value of ENE in patients with NPC were limited. As per evidence, CT and MRI exhibit similar accuracies in the diagnosis of ENE when compared with pathological assessment methods.²² Several studies related to NPC have shown that patients with ENE were associated with high risk of metastasis and poor outcome.^{10–13} In the report related to 1616 patients with NPC, the patients with rENE(+) had a significantly lower 5-year DMFS (73.8% vs 88.4%, $p<0.01$) and OS (77.3% vs 87.6%, $p<0.01$) than patients with rENE(-), and proposed to refine the N-classification according to the rENE.¹² In a retrospective analysis of 1226 patients, Liu et al showed that rENE(+) was an independent prognostic factor for OS, but not for PFS and DMFS.¹³ Similar to Liu et al's report, we also found that ENE was a negative independent factor for DMFS and OS.¹³ Furthermore, recent studies have shown that the grade of ENE according to the extent can be more accurate to predict the survival. In a study by Lu et al,¹² the ENE(+) was grading as three levels as G1, G2, and G3, and the results showed that grade G2 and G3 ENE were independent prognostic factors for distant metastasis and death in NPC. In another study reported by Ai et al,¹¹ the ENE(+) was graded as follows: G1 (infiltration of surrounding fat) and G2 (infiltration of muscle/skin). It further showed that patients with G2 ENE were associated with significantly poorer RRFS, DMFS, and OS than those with G1 ENE.

Necrosis is another valuable morphological feature in the diagnosis of nodal metastasis and is common in NPC patients with an incidence of 22–42%.³ Previous studies

Table 3 Multivariate Analysis of Prognostic Factors

Variables	HR Value	95% CI	P value
DSS			
Age	1.47	1.20–1.80	0.01
Gender	1.35	1.06–1.73	<0.01
LDH	1.64	1.19–2.24	0.01
CNN	1.78	1.39–2.26	<0.01
ENE	1.43	1.10–1.85	<0.01
T stage	1.81	1.53–2.08	0.01
N stage	1.42	1.23–1.63	<0.01
OS			
Age	1.62	1.33–1.97	<0.01
Gender	1.35	1.07–1.70	0.01
LDH	1.58	1.16–2.15	0.01
CNN	1.64	1.31–2.07	<0.01
ENE	1.33	1.05–1.70	<0.01
T stage	1.78	1.56–2.04	0.01
N stage	1.41	1.24–1.62	<0.01
PFS			
Gender	1.52	1.17–1.96	0.01
LDH	1.58	1.45–2.05	0.03
CNN	1.71	1.33–2.17	<0.01
ENE	1.39	1.07–1.81	<0.01
T stage	1.60	1.39–1.84	0.01
N stage	1.34	1.16–1.55	<0.01
DMFS			
Gender	1.60	1.13–2.26	0.01
T stage	1.72	1.42–2.08	<0.01
N stage	1.62	1.34–1.96	0.01
CNN	1.81	1.29–2.55	<0.01
ENE	1.60	1.11–2.30	<0.01
LRFS			
T stage	2.05	1.62–2.68	<0.01
LDH	1.81	1.07–3.06	0.01
CNN	1.57	1.62–2.20	0.01
RRFS			
N stage	1.58	1.12–2.51	<0.01
CNN	4.20	2.09–8.45	<0.01

have shown that tumor necrosis was associated with tumor hypoxia induced by the high tumor volume and rapid tumor growth.²³ The presence of hypoxia in the tumor exhibits poor sensitivity to chemoradiotherapy and accelerates progression during treatment. Furthermore, studies have shown the association between the presence of CNN on CT and the poor survival after chemoradiotherapy in patients with head and neck cancer including NPC. Zoumalan et al reported that CNN at the

preoperative CT was a useful indicator of ENE and an important negative prognostic indicator in patients with HNSCC.²⁴ In Lan et al's²⁵ retrospective analysis that included 1800 NPC patients the 5-year OS and DMFS rates of the CNN and non-CNN groups were 78.8% vs 91.8% and 78.4% vs 91.6%, respectively. The distant metastasis rate in the CNN group was 18.7%, significantly higher than that in the non-CNN group (4.6%) ($p<0.01$). In a study by Liu et al, CNN on MRI was also demonstrated as a significant negative prognostic factor for OS, LRRFS, and DMFS, and patients with CNN had significantly inferior 5-year OS (82.6% vs 87.8%), LRRFS (86% vs 92.1%), and DMFS (81.6% vs 89.5%) than those without CNN.¹³ Similar to these results, the present study also indicated that nodal necrosis was associated with poor survival, and patients with CNN had a poorer 10-year DSS (70.8% vs 88.6%) and DMFS (80.8% vs 91.9%) than those without CNN, respectively.

Series nomograms based on independent factors have been established to predict the survival in NPC patients and shown to be more accurate than the TNM staging systems, which is helpful for selection of patients with high risk of treatment failures.^{26,27} Such patients may benefit from the more aggressive therapy than others. For patients with high risk of local recurrence, neoadjuvant chemotherapy was recommended by reducing tumor volume and improving tumor control.²⁷ Furthermore, adjuvant chemotherapy after radiotherapy may be administered for patients with high risk of distant metastasis.²⁸ However, most nomograms do not include nodal features such as ENE and CNN. In our study, the nomogram that included ENE and CNN showed better accuracy in predicting the 5- and 10-year DSS than the one that did not include these nodal features. The former nomogram may hence be more appropriate than the latter to stratify patients requiring individual treatment.

Our study has some limitations. First, this is a retrospective study related to the influence of nodal features on survival; therefore, some selection bias related to the treatment might have influenced the results. Second, for the diagnosis of ENE and CNN was based on the MRI, the diagnostic accuracy may be poorer when compared with the histology. Third, the prognostic nomogram was not externally validated and future external validation with larger cohorts from

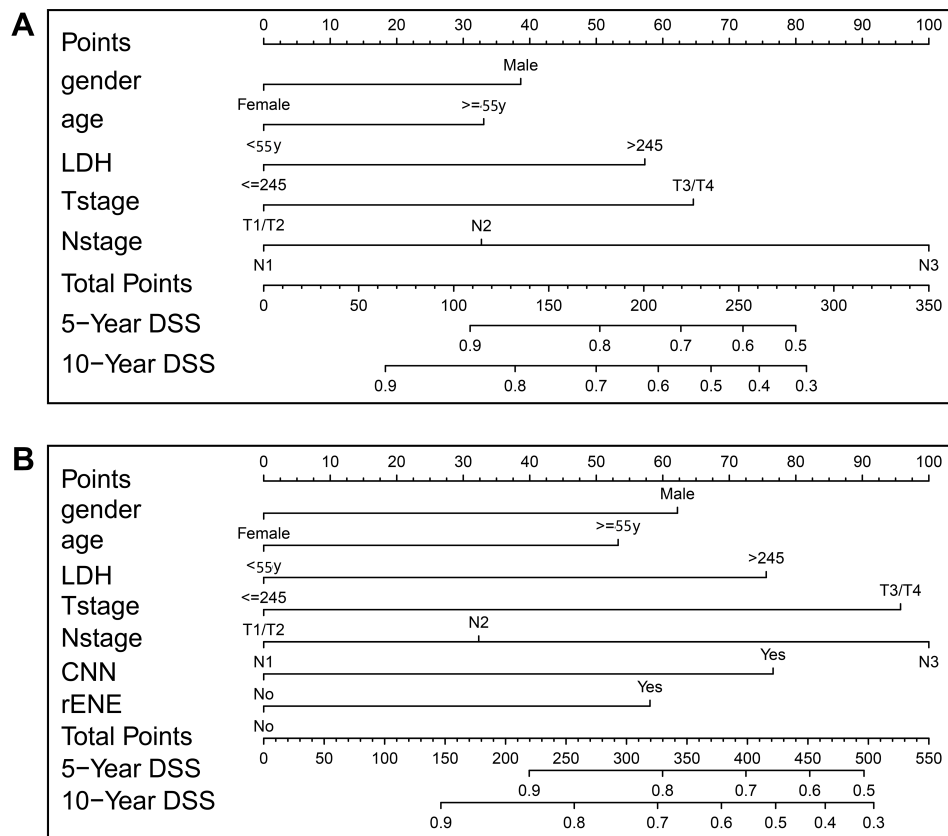

Figure 4 Nomogram (A) (without nodal features) and nomogram (B) (with nodal features) developed for the 5- and 10-year prediction of disease-specific survival (DSS).

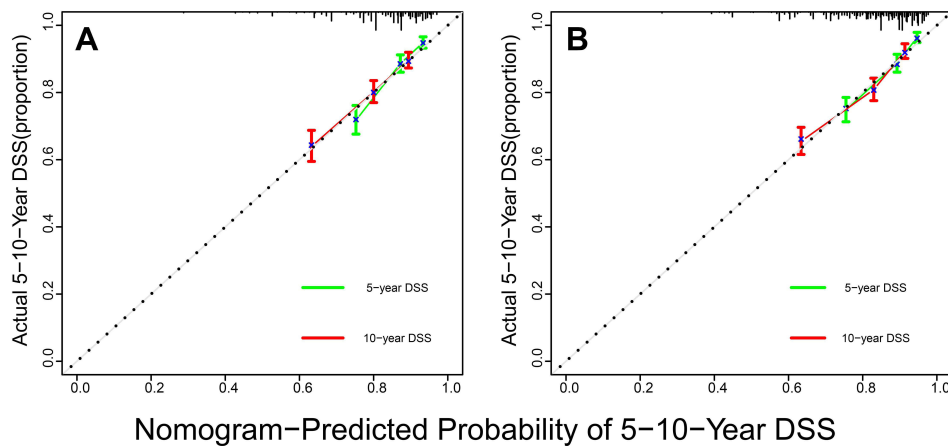

Figure 5 The calibration curve for predicting the 5- and 10-year DSS with nomogram (A) and nomogram (B).

other centers/institutions are warranted for validation of our results.

In conclusion, the nodal features including ENE and CNN were independent negative prognostic factors for

DSS and DMFS in patients with NPC, and the nomogram that included the nodal features showed better accuracy in predicting survival than the nomogram that excluded the nodal features.

Data Sharing Statement

The data supporting the conclusion of this article is available from Yun-Ming Tian and Fei Han.

Funding

This work was supported by the Medical Scientific Research Foundation of Guangdong Province of China (A2020504).

Disclosure

Yun-Ming Tian and Lei Zeng shared the first authorship. Li Bai and Fei Han shared the senior authorship. The authors report no conflicts of interest in this work.

References

1. Yu MC, Yuan JM. Epidemiology of nasopharyngeal carcinoma. *Semin Cancer Biol.* 2002;12(6):421–429. doi:10.1016/S1044579X02000858
2. Bray F, Ferlay J, Soerjomataram I, et al. Global cancer statistics 2018: GLOBOCAN estimates of incidence and mortality worldwide for 36 cancers in 185 countries. *CA Cancer J Clin.* 2018;68(6):394–424. doi:10.3322/caac.21492
3. Mao YP, Liang S-B, Liu L-Z, et al. The N staging system in nasopharyngeal carcinoma with radiation therapy oncology group guidelines for lymph node levels based on magnetic resonance imaging. *Clin Cancer Res.* 2008;14(22):7497–7503. doi:10.1158/1078-0432.CCR-08-0271
4. Ng SH, Chang TC, Ko SF, et al. Nasopharyngeal carcinoma: MRI and CT assessment. *Neuroradiol.* 1997;39(10):741–746. doi:10.1007/s002340050499
5. Pan JJ, Ng WT, Zong JF, et al. Proposal for the 8th edition of the AJCC/UICC staging system for nasopharyngeal cancer in the era of intensity-modulated radiotherapy. *Cancer.* 2016;122(4):546–558. doi:10.1002/cncr.29795
6. Liu JT, Kann BH, De B, et al. Prognostic value of radiographic extracapsular extension in locally advanced head and neck squamous cell cancers. *Oral Oncol.* 2016;52:52–57. doi:10.1016/j.oraloncology.2015.11.008
7. Myers JN, Greenberg JS, Mo V, Roberts D. Extracapsular spread, A significant predictor of treatment failure in patients with squamous cell carcinoma of the tongue. *Cancer.* 2001;92(12):3030–3036. doi:10.1002/1097-0142(20011215)92:12<3030::AID-CNCR10148>3.0.CO;2-P
8. Billfalk-Kelly A, Yu E, Su J, et al. Radiologic extranodal extension portends worse outcome in cN+ TNM-8 stage I human papillomavirus-mediated oropharyngeal cancer. *Int J Radiat Oncol Biol Phys.* 2019;104(5):10176–11027. doi:10.1016/j.ijrobp.2019.03.047
9. Compton C, Hess KR, Halabi S, et al. Risk models for individualized prognosis in the practice of precision oncology. In: *AJCC Cancer Staging Manual*. 8th ed. Springer International Publishing; 2017:47–52
10. Zhang LL, Li J-X, Zhou G-Q, et al. Influence of cervical node necrosis of different grades on the prognosis of nasopharyngeal carcinoma patients treated with intensity-modulated radiotherapy. *J Cancer.* 2017;8(6):959–966. doi:10.7150/jca.17998
11. Ai QY, King AD, Poon DMC, et al. Extranodal extension is a criterion for poor outcome in patients with metastatic nodes from cancer of the nasopharynx. *Oral Oncol.* 2019;88:124–130. doi:10.1016/j.oraloncology.2018.11.007
12. Lu T, Hu Y, Xiao Y, et al. Prognostic value of radiologic extranodal extension and its potential role in future N classification for nasopharyngeal carcinoma. *Oral Oncol.* 2019;99:104438. doi:10.1016/j.oraloncology.2019.09.030
13. Liu Y, Chen S, Dong A, et al. Nodal grouping in nasopharyngeal carcinoma: prognostic significance, N classification, and a marker for the identification of candidates for induction chemotherapy. *Eur Radiol.* 2020;30(4):2115–2124. doi:10.1007/s00330-019-06537-6
14. Brekel MW, Stel HV, Castelijns JA, et al. Cervical lymph node metastasis: assessment of radiologic criteria. *Radiology.* 1990;177(2):379–384. doi:10.1148/radiology.177.2.2217772
15. Som PM. Update on imaging metastatic cervical lymph nodes: criteria and differential diagnosis. *Am J Roentgenol.* 1992;158(5):961–969. doi:10.2214/ajr.158.5.1566697
16. Tian YM, Liu M-Z, Zeng L, et al. Long-term outcome and pattern of failure for patients with nasopharyngeal carcinoma treated with intensity-modulated radiotherapy. *Head Neck.* 2019;41(5):1246–1252. doi:10.1002/hed.25545
17. Harrell FE Jr, Lee KL, Mark DB. Multivariable prognostic models: issues in developing models, evaluating assumptions and adequacy, and measuring and reducing errors. *Stat Med.* 1996;15(4):361–387. doi:10.1002/(SICI)1097-0258(19960229)15:4<361::AID-SIM168>3.0.CO;2-4
18. Frank EHJ Harrell Miscellaneous. R Package version 3.6.1.; 2019. Available from: <http://CRAN.Rproject.org/package/Hmisc>. Accessed June 9, 2021.
19. Au KH, Ngan RKC, Ng AWY, et al. Treatment outcomes of nasopharyngeal carcinoma in modern era after intensity modulated radiotherapy (IMRT) in Hong Kong: a report of 3328 patients (HKNPCSG 1301 study). *Oral Oncol.* 2018;77:16–21. doi:10.1016/j.oraloncology.2017.12.004
20. Lee AW, Poon YF, Foo W, et al. Retrospective analysis of 5037 patients with nasopharyngeal carcinoma treated during 1976–1985: overall survival and patterns of failure [J]. *Int J Radiat Oncol Biol Phys.* 1992;23(2):261–270. doi:10.1016/0360-3016(92)90740-9
21. Pereira ER, Kedrin D, Seano G, et al. Lymph node metastases can invade local blood vessels, exit the node, and colonize distant organs in mice. *Science.* 2018;359(6382):1403–1407. doi:10.1126/science.aal3622
22. Kimura Y, Sumi M, Sakihama N, Tanaka F, Takahashi H, Nakamura T. MR imaging criteria for the prediction of extranodal spread of metastatic cancer in the neck. *AJNR Am J Neuroradiol.* 2008;29(7):1355–1359. doi:10.3174/ajnr.A1088
23. Ljungkvist AS, Bussink J, Rijken PFJW, et al. Vascular architecture, hypoxia, and proliferation in first-generation xenografts of human head-and-neck squamous cell carcinomas. *Int J Radiat Oncol Biol Phys.* 2002;54(1):215–228. doi:10.1016/S0360-3016(02)02938-3
24. Zoumalan RA, Kleinberger AJ, Morris LGT, et al. Lymph node central necrosis on computed tomography as predictor of extracapsular spread in metastatic head and neck squamous cell carcinoma: pilot study. *J Laryngol Otol.* 2010;124(12):1284–1288. doi:10.1017/S0022215110001453
25. Lan M, Huang Y, Chen C-Y, et al. Prognostic value of cervical nodal necrosis in nasopharyngeal carcinoma: analysis of 1800 patients with positive cervical nodal metastasis at MR imaging. *Radiology.* 2015;276(2):536–544. doi:10.1148/radiol.15141251
26. Tang LQ, Li CF, Li J, et al. Establishment and validation of prognostic nomograms for endemic nasopharyngeal carcinoma. *J Natl Cancer Inst.* 2015;14:108.
27. Zeng L, Guo P, Li J-G, et al. Prognostic score models for survival of nasopharyngeal carcinoma patients treated with intensity-modulated radiotherapy and chemotherapy. *Oncotarget.* 2015;6(36):39373–39383. doi:10.18632/oncotarget.5781
28. Sun Y, Li W-F, Chen N-Y, et al. Induction chemotherapy plus concurrent chemoradiotherapy versus concurrent chemoradiotherapy alone in locoregionally advanced nasopharyngeal carcinoma: a Phase 3, multicentre, randomised controlled trial. *Lancet Oncol.* 2016;17(11):1509–1520. doi:10.1016/S1470-2045(16)30410-7

Cancer Management and Research

Dovepress

Publish your work in this journal

Cancer Management and Research is an international, peer-reviewed open access journal focusing on cancer research and the optimal use of preventative and integrated treatment interventions to achieve improved outcomes, enhanced survival and quality of life for the cancer patient.

The manuscript management system is completely online and includes a very quick and fair peer-review system, which is all easy to use. Visit <http://www.dovepress.com/testimonials.php> to read real quotes from published authors.

Submit your manuscript here: <https://www.dovepress.com/cancer-management-and-research-journal>