

Primary Hepatoid Adenocarcinoma of the Lung: A Systematic Literature Review

Zhitao Chen^{1,*}, Chenchen Ding^{1,*}, Ting Zhang¹, Yahui He^{1,2}, Guoping Jiang¹

¹Department of Hepatobiliary Surgery, Shulan (Hangzhou) Hospital Affiliated to Zhejiang Shuren University Shulan International Medical College, Hangzhou, People's Republic of China; ²School of Medicine, Zhejiang Shuren University, Hangzhou, People's Republic of China

*These authors contributed equally to this work

Correspondence: Guoping Jiang, Department of Hepatobiliary Surgery, Shulan (Hangzhou) Hospital Affiliated to Zhejiang Shuren University Shulan International Medical College, 848# Dongxin Road, Hangzhou City, Zhejiang Province, People's Republic of China, Tel +86-0571-87236570, Email guoping.jiang@shulan.com

Background: Hepatoid adenocarcinoma (HAC) of the lung (HAL) is a rare and aggressive extrahepatic adenocarcinoma with an unknown etiology and unfavorable prognosis, which is similar to the pathophysiological characteristics of hepatocellular carcinoma (HCC).

Methods: We first presented a 67-year-old patient diagnosed with HAC in the right middle lobe of the lung. Then, a systematic literature search was performed for HAL cases recorded between 1990 and 2020 based on three databases. The clinicopathological features, therapeutic method, and prognosis of this rare disease were reviewed, and corresponding prognostic factors were explored using Kaplan–Meier (K-M) curve and Cox proportional hazards regression model. Additionally, the potential biological mechanisms of HAL were further explored and compared with HCC and lung adenocarcinoma (LUAD) based on online databases.

Results: In the present study, we reported an HAL patient who underwent surgical resection combined with chemotherapy and succumbed to disease 13 months after surgery. Additionally, a total of 43 experimental studies with 49 HAL patients, including the present case, met the inclusion criteria and were included in the present review. We found that HAL is characterized by a male-dominated incidence and is more common in the right lung. Patients in the surgical subgroup have a better prognosis than those in the non-surgical subgroup ($p = 0.034$). Moreover, the Cox proportional hazards regression model demonstrated that surgical resection can significantly improve the prognosis of HAL patients ($p = 0.016$). HAL is a rare disease associated with gene mutations that has a distinctive cause and unique pathogenesis. Additionally, Afatinib and Gefitinib may be new effective agents to better combat HAL.

Conclusion: In conclusion, males may exhibit an increased risk of developing HAL and poorer prognosis than females. Surgical resection combined with chemotherapy may prolong the survival of patients with HAL. HAL has its unique clinicopathological characteristics and biological mechanisms.

Keywords: hepatoid adenocarcinoma, HAL, prognosis, biological mechanisms, review

Introduction

Hepatoid adenocarcinoma (HAC) is a relatively rare extrahepatic adenocarcinoma with microscopic features resembling those of hepatocellular carcinoma (HCC). HAC often expresses α -fetoprotein (AFP) in the tumor cells and has an unfavorable prognosis and unknown pathogenesis with an occurrence rate of less than 1% worldwide.^{1,2} Histopathological characteristics of HACs have shown that the tissue of this tumor contains an intermingling of neuroendocrine carcinoma, signet-ring cells, papillary adenocarcinoma, typical acinar, or pure HAC tissues,^{3,4} which play a significant role in the diagnosis of HAC. HAC can occur almost everywhere in extrahepatic organs, including the ovary,⁵ endometrium,^{6,7} bladder,⁸ pancreas,⁹ and stomach.¹⁰ However, HAC arising from the lung is extremely rare, with an incidence of less than 5% among cases of malignant lung tumor.¹¹

The oncogenic mechanisms and biological significance of the hepatoid adenocarcinoma of the lung (HAL) remain unclear, and clinical presentations are atypical depending on the anatomic location.² Although elevated AFP and imaging

findings may provide some indications for the clinical diagnosis of HAL, morphological and immunohistochemical examinations are required for the accurate diagnosis of most lesions.^{1,3} To date, a standardized consensus regarding HAL management has not been reached due to limited experience with this rare disease. Surgical resection may be the only potentially curative treatment for HAL, but the effect of surgical treatment remains inadequate for advanced patients. In addition, HAL has a high mortality rate and a poor prognosis due to its extensive vascular, lymphatic invasions, and frequent metastasis to other organs.

Previous studies have shown that HAL tends to mimic HCC in terms of histopathology and immunohistochemistry (IHC). Additionally, many researchers have explored the clinicopathological features, treatment, and prognosis of this unusual disease and made some progress.^{2,3,12,13} However, these efforts are insufficient. The molecular alterations, functional information, and enrichment pathway of HAL-related oncogenes have not been investigated. In this study, an unusual HAC in the right middle lobe of the lung in a 67-year-old Chinese male patient was presented. Previous cases of HACs in the lung were reviewed from the English literature to provide centralized clinicopathological information and identify potential biological mechanisms for patients with HAL.

Materials and Methods

Study Design

To our knowledge, there remains no standardized consensus regarding the treatment of HAC in the lung due to limited experience with this rare disease. Previous studies have shown that clinicopathological characteristics, including age, gender, tumor location, tumor size, T classification, and the serum AFP level, may be related to the prognosis of patients with HAL. We conducted a systematic review of the literature to assess the optimal therapeutic model and explore potential prognostic predictors for HAL patients. In this study, English literature was selected from PubMed, MEDLINE, and Web of Science databases from 1990 to December 2020. According to the inclusion and exclusion criteria, we selected 42 articles to read full-texts. Then, the clinicopathological characteristics and therapeutic model of patients were obtained for literature records. The study design is outlined below. Ethical approval is not required because this study is based on aggregate data and does not involve experiments on humans or animals.

Data Sources and Search Strategy

This review conforms to the Preferred Reporting Items for Systematic Reviews and Meta-Analysis (PRISMA) statement.¹⁴ Several electronic databases, including PubMed, MEDLINE, and Web of Science, were searched systematically using predetermined terms “Hepatoid adenocarcinoma”, “HAC”, “HAL”, “lung”, and “pulmonary” between January 1, 1990 and December 31, 2020 (This work was accomplished by two independent reviewers: Zhitao Chen and Chenchen Ding). In this study, 1990 was selected as the starting year for search because the conception of HAC was first introduced in this year.¹⁵ In addition, the electronic search strategy was supplemented by hand-searching reference lists of key articles.

Study Selection Criteria

Two independent reviewers (Zhitao Chen and Chenchen Ding) chose eligible articles by examining titles, abstracts, and the full text. The literature will be included if it meets the following criteria: (i) The diagnosis of HAL is confirmed by histopathological inspection; (ii) There are clear therapies. The literature will be excluded if it meets the following criteria: (i) The case is not histopathologically diagnosed as primary HAL; (ii) Combined with other tumors; (iii) Lack of available full text in the literature.

Data Extraction

Two independent reviewers (Zhitao Chen and Chenchen Ding) extracted and evaluated the data from all included studies. Basic information, such as the name of the first author, year of publication, country of study, age of patients, gender, and smoking status, was collected. Clinicopathological features including symptoms, tumor location, tumor sizes, serum AFP levels, and TNM classification were collected. Additionally, therapies and prognosis data were also collected. The overall

survival (OS) period was defined as the period from surgery to death (patients alive were censored at the last follow-up). The median survival time (MST) was calculated for all-cause mortality, defined as the time from HAL diagnosis until the cumulative survival proportion reached 50%.

Statistical Analysis

All statistical analyses were performed using SPSS Statistics version 19.0 software (IBM, Armonk, NY, USA), with $p < 0.05$ as a threshold of statistical significance. Basic information and clinicopathological features of patients, including country of study, gender of patients, the proportion of smoker cases, symptoms, tumor location, and proportion of serum AFP-positive cases, were expressed in percentage. Furthermore, the Kolmogorov–Smirnov test was used to determine whether the metrological data followed the normal distribution. Normally distributed data were reported using the mean, and non-normally distributed data were reported using the median with corresponding 25th and 75th percentiles. Survival curves were calculated by the Kaplan–Meier (K-M) method, and independent prognostic factors were analyzed by the Cox proportional hazard regression model.

Results

After the selection procedure in Figure 1, the search revealed 48 reported cases with primary HAL since 1990. Eventually, a total of 49 cases, including the present case, were summarized and conducted to better understand primary HAL^{1–3,13,16–53} (Table 1). The geographical distribution of reported cases was explored, with the majority of reported cases in Asia (30.6% in China and 22.4% in Japan).

Case Report

A 67-year-old Chinese male with a 30-year history of smoking 60 cigarettes per day was admitted to Shulan (Hangzhou) Hospital on October 27, 2020. The patient complained of a 2-month history of cough but no fever, jaundice, or weight loss. A week ago, the patient presented to a local hospital for a consultation, and the chest X-ray examination showed a mass in the right middle lobe of the lung located near the hilar area. Subsequently, the patient was admitted to our hospital for further treatment. Laboratory work-ups of the patient on admission showed a slightly elevated leukocyte count ($13.2 \times 10^9/L$, normal $3.5\text{--}9.5 \times 10^9/L$) and a significantly elevated c-reactive protein (131.0 mg/dL, normal 0–10.0 mg/L). Systemic tumor marker tests showed a significantly elevated carbohydrate antigen (CA) 19–9 (623.2 U/mL,

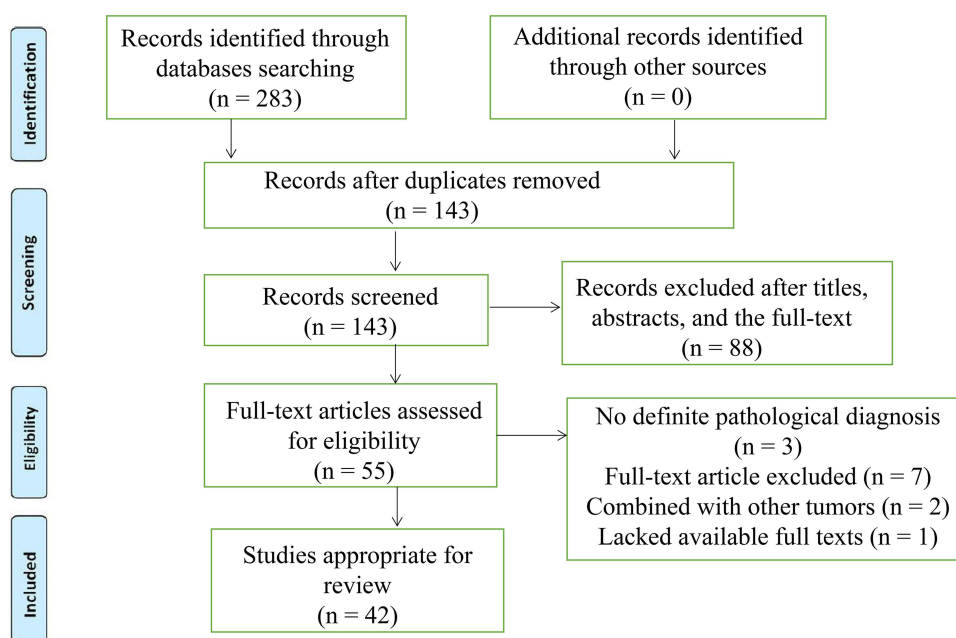

Figure 1 The flowchart of literature selection.

Table I Reported Cases of Hepatoid Adenocarcinoma of the Lung (HAL) in the English Literature

First Author, Year	Country	Age (Years)/ Sex	Location	Symptom	Smoker	Tumor Marker	Size (cm)	TNM	Treatment	Survival/Fustat
Okunaka et al 1992 ¹⁹	Japan	49/male	RUL	Cough, bloody sputum	UN	AFP	6	eT3	RS	11 months/alive
Yoshino et al 1996 ²⁹	Japan	54/male	RUL	None	UN	AFP+CEA	2	pT1bN0M0	RS	24 months/alive
Carlinfante et al 2000 ³⁰	Italy	82/male	LLL	Cough, dyspnea	Yes	Normal	3.5	cT2aN0M0	RS	84 months/alive
Hayashi et al 2002 ³¹	Japan	55/male	RUL	UN	Yes	CEA	6.5	pT3N0M0	RS	32 months/alive
Arnould et al 1997 ²⁵	France	36/male	LUL	Weight loss, asthenia, anorexia	Yes	AFP	11	pT4N2	C + RS	7 months/dead
Hiroshima et al 2002 ²⁶	Japan	71/male	RLL	Common cold	Yes	AFP+CA19-9 +CA125	10.5	pT3N1M0	RS	12 months/dead
	Japan	70/male	RUL	UN	Yes	AFP	6	pT4N2M0	RS	5 months/dead
	Japan	64/female	RLL	UN	Yes	AFP	3.3	T4N2M0	RS + C+ R	24 months/dead
Terracciano et al 2003 ³²	Switzerland	49/male	LLL	Cough, dyspnea	UN	AFP	5	pT2bN0M0	RS	2 months/dead
Oshiro et al 2004 ³³	Japan	77/male	RLL	UN	UN	AFP+PIVKA- II	18	cT2N0M0	RS	18 months/dead
Wu et al 2007 ³⁴	China	50/male	RUL	Weight loss	Yes	Normal	6	cT2N1M0	RS	45 months/alive
Kishimoto et al 2008 ³⁵	Japan	64/male	LLL	UN	UN	AFP	7.5	cT3N0M0	RS	UN
Fornasa et al 2010 ²¹	Italy	68/female	LUL	Shoulder pain	No	Normal	4.5	pT2bN0M1	C	15 months/alive
Papatsimpas et al 2011 ²²	Greece	48/male	RUL	Shoulder pain	UN	AFP	20	cT4	C+ R	6 months/dead
Kitada et al 2011 ³⁶	Japan	69/male	RLL	Epigastric pain	Yes	CA19-9+AFP+CEA	6.5	pT3N2M0	C+ RS	12 months/alive
Valentino et al 2012 ²⁰	Italy	71/male	RLL	Chest pain	No	CA19-9+AFP	1.8	pT1N0M1	C+ R+ RS	4 months/dead
Mokrim et al 2012 ³⁷	Morocco	52/male	LUL	Dyspnea, weight loss, chest pain	Yes	AFP	12	cT4N1M0	C	7 months/alive
Khozin et al 2012 ³⁸	America	56/female	RML	Chest pain, cough, night sweats	Yes	Normal	5.5	cT4	C	6 months/alive
Lin et al 2013 ³⁹	China	66/male	RUL	Cough, dyspnea	Yes	AFP	7.4	cT3N2M0	RS + C	15 months/alive
Cavalcante et al 2013 ⁴⁰	Brazil	66/male	RLL	Cough, dyspnea, weight loss	Yes	CEA	5	pT2bN0M0	None	0.4 months/dead
Che et al 2014 ⁴¹	China	66/male	LUL	Back pain	Yes	AFP	10	pT4N1M0	C+ R	36 months/dead
Shaib et al 2014 ⁴²	America	53/female	RUL	Chest pain	Yes	AFP	9.5	pT3N0M0	RS + C	48 months/alive
Haninger et al 2014 ¹⁷	America	51/male	RUL	Cough	Yes	UN	4.2	cT2bN3M0	C+ R+ RS	14 months/dead
	America	52/male	RUL	None	Yes	UN	2.5	pT1bN0M1b	C+ R+ RS	37 months/alive
	America	64/male	LUL	None	Yes	UN	3.2	cT2aN0M1b	C+ R+ RS	10 months/alive
	America	54/female	LUL	Chest pain	Yes	UN	1	cT1aN0M1b	C+ R+ RS	108 months/alive
	America	60/male	RUL	Cough, Weight loss	Yes	AFP	11.2	cT3N2M1b	C+ R	1 months/alive
Gavrancic et al 2015 ²⁷	America	64/male	RUL	Cough, hemoptysis	UN	AFP	3.8	cT2aN2M1	C+ R+ T	11 months/dead
Grossman et al 2016 ¹	America	54/male	RUL	Cough, dyspnea, hemoptysis weight loss	Yes	Normal	5.1	pT4N0M1b	C+ R	4 months/dead
Motooka et al 2016 ¹⁸	Japan	69/male	LUL	UN	Yes	AFP	4.3	cT2aN0M0	RS + C	51 months/alive
Sun et al 2016 ⁴³	China	59/male	RUL	Cough	Yes	Normal	4.5	pT2aN0M0	RS	23 months/alive

Qian et al 2016 ⁴⁴	China	79/male	RUL	Cough, sputum	Yes	CEA +AFP	2.7	cT1cN0M0	T	0.83 months/dead
Wang et al 2016 ⁴⁵	China	56/male	RUL	None	UN	UN	4.8	cT2N1M0	UN	UN
Valle et al 2017 ⁴⁶	America	61/male	Left lung	Chest pain	UN	UN	UN	cT4NxM1	C+ R	55 months/dead
Basse et al 2018 ²⁸	France	43/male	UN	None	Yes	UN	UN	cTxN3M1	C + T + I	UN
Yang et al 2019 ³	China	70/male	LLL	Cough, hemoptysis, sputum	Yes	UN	6	pT3N1M0	RS	18 months/dead
Ayub et al 2019 ⁴⁷	America	61/male	RUL	None	Yes	UN	2.3	pT1N0M0	RS +R	6 months/dead
Kuan et al 2019 ⁴⁸	America	47/male	RUL	Chest pain, fatigue, edema	Yes	UN	14	cT4N0M0	RS	4 months/dead
Chen et al 2019 ²	China	53/male	RUL	Cough, sputum, fever	No	AFP	5.3	pT3N0M0	RS +C+T	36 months/alive
Li et al 2019 ²⁴	China	71/male	RLL	Stomachache, fatigue	No	AFP	7	T4N3M1	R	5 months/dead
Wang et al 2019 ⁴⁹	China	70/male	RUL	None	Yes	UN	6	cT3N2M1	C + R + T	9 months/dead
Shi et al 2019 ⁵⁰	China	60/male	RUL	Cough, sputum	Unknown	AFP	7	pT3N2M0	RS + C	15 months/dead
Miyama et al 2020 ²³	Japan	58/male	RLL	Cough, dyspnea	Unknown	CEA	6	pT3NxM1	C	6 months/dead
Wang et al 2020 ⁵¹	China	41/male	RUL	Fever, chest pain	Yes	NSE+SCC	5.8	pT3N3M0	R	12 months/dead
Chen et al 2020 ¹⁶	China	65/female	RLL+LLL	None	No	AFP	9.2	pT4NxM1	C+ T+ I	52 months/dead
Chen et al 2020 ¹³	China	63/male	RUL+LLL	Lumbar soreness	Unknown	CEA+CA19-9 +CA72-4 +CYFPA21-I	UN	pT4N3M1	Palliative surgery	4 months/dead
Muroyama et al 2020 ⁵²	America	66/male	LUL	Alexia, fatigue	Yes	AFP	8	T4N3M1b	C+R	19 months/dead
Tonyali et al 2020 ⁵³	Turkey	62/female	LUL	Back pain	Yes	AFP	8	T4N1M0	RS +C+I+R	14 months/dead
Current case	China	67/male	RML	Cough	Yes	CA19-9, CA125, CA72-4, SCC CYFRA21-I,	7.1	T4N1M0	C+ RS	13 months/dead

Abbreviations: LUL, left upper lobe; RUL, right upper lobe; RLL, right lower lobe; LLL, left lower lobe; RML, Right middle lobe; UN, unknown; RS, radical surgery; C, chemotherapy; I, Immunotherapy; R, Radiotherapy; T, Targeted therapy; AFP, Alpha fetoprotein; CA19-9, Carbohydrate antigen 19-9; CA72-4, Carbohydrate antigen 72-4; CA125, Carbohydrate antigen 125; SCC, Squamous cell carcinoma antigen; CYFRA21-I, Cytokeratin fragment 21-I; CEA, Carcinoembryonic antigen; NSE, neuron-specific enolase; PIVKA-II, Protein Induced by Vitamin K Absence or Antagonist-II.

normal 0–24.0 U/mL), CA 125 (67.3 U/mL, normal 0–43.0 U/mL), CA 72-4 (57 IU/mL, normal 0–7.0 IU/mL), cytokeratin-19-fragment (CYFRA21-1) (8.2 ng/mL, normal 0–3.3 ng/mL), and squamous cell carcinoma antigen (9.2 ng/mL, normal 0–1.8 ng/mL). Carcinoembryonic antigen (CEA) and AFP levels were within normal limits.

The thoracic computed tomography (CT) showed a 7.1×5.3 cm ill-defined mass located in the right middle lobe of the lung, and an enhanced CT scan revealed markedly inhomogeneous enhancement (Figure 2A–D). In addition, multiple enlarged lymph nodes were found in the right hilar area and mediastinum. Fiberbronchoscopy was unremarkable, except for a focal mucosal thickening in the right tracheal wall with multiple lymphadenectasis in stations 4R and 7 (Figure 3A). Preoperational imaging studies of systemic organs excluded the presence of metastatic disease and other primary tumors. Subsequently, the patient underwent endobronchial ultrasound-guided transbronchial needle aspiration (EBUS-TBNA) under local anesthesia (Figure 3B). After identification and analysis of the irregular mass in the right middle lobe of the lung, endoscopic ultrasonography-guided fine-needle aspiration (EUS-FNA) (OLYMPUS NA-201SX-4021 Single Use Aspiration Needle) was performed on suspected lesions. Moreover, bronchoalveolar lavage fluid was collected. Microscopy showed that the bronchoalveolar lavage fluid is composed of inflammatory cells containing few heteromorphic cells (Figure 3C). Staining of the suspected mass with hematoxylin and eosin revealed poorly differentiated carcinoma with tumor cell morphology resembling the HCC (Figure 3D). Additionally, in combination with immuno-histochemical reactions, the mass in the lung can be diagnosed as HAL (T4N1M0, Stage IIIB based on the TNM Classification of lung cancers, 8th edition).

After a multidisciplinary team (MDT) discussion, complete resection (R0 resection) of the tumor was difficult considering that the tumor was too close to the hilar area. Additionally, previous cases of HAL have proved that neoadjuvant chemotherapy may be effective. To date, no standard neoadjuvant chemotherapy regimen has been established for HAL, considering that albumin-bound paclitaxel combined with cisplatin is recommended as first-line regimens for non-small cell lung carcinomas. Subsequently, the patient received systemic chemotherapy with albumin-bound paclitaxel 125 mg/m² on days 1 and 8 and cisplatin 25 mg/m² on days 1 to 3. The neoadjuvant chemotherapy cycles were repeated every 3 weeks. After three cycles of chemotherapy, a chest CT was performed to further evaluate

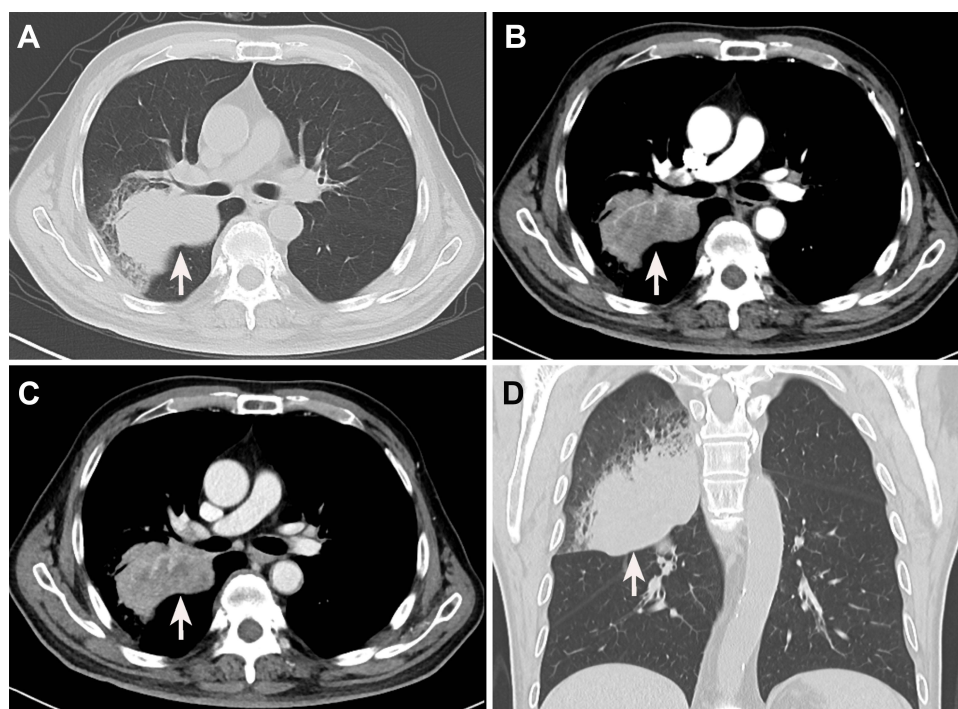

Figure 2 Preoperative enhanced computed tomography images of the chest. (A) A plain chest CT scan reveals a mass-like lesion in the right upper lung with an irregular margin (white arrow). (B) The mass is markedly enhanced in the arterial phase (white arrow). (C) The enhancement of the venous phase is slightly weaker than that of the venous phase (white arrow). (D) Coronal sections reveal an irregular lesion in the right upper lung.

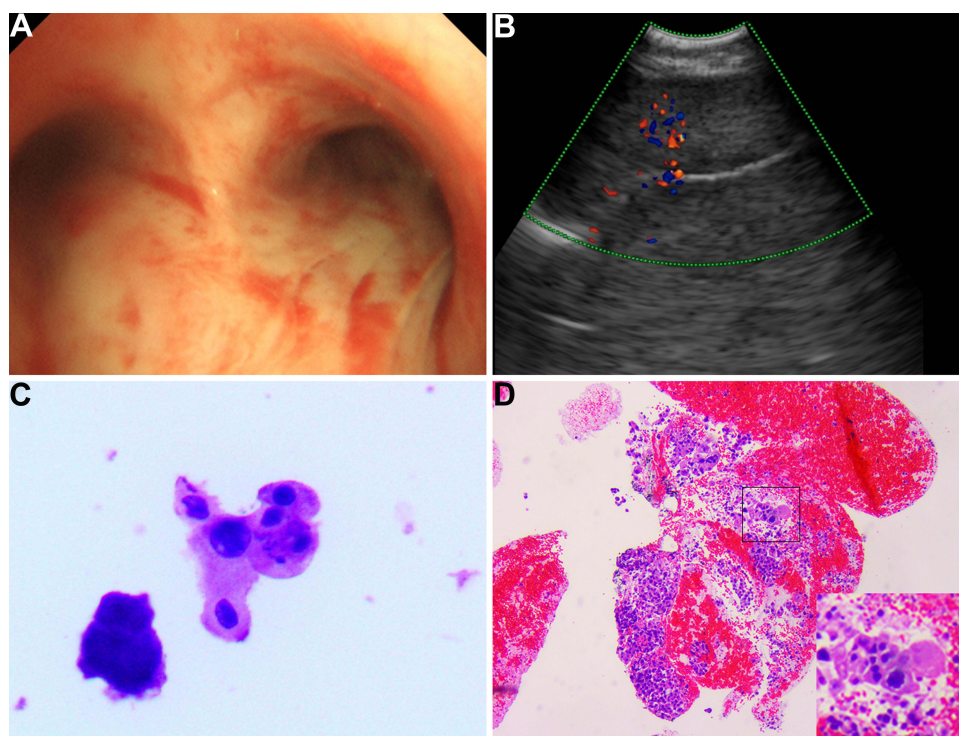

Figure 3 The image of fiber bronchoscopy, endobronchial ultrasonography (EBUS), and pathology. **(A)** Fibronchofibroscopy examination reveals a focal mucosal thickening of the right tracheal wall. **(B)** EBUS shows right pulmonary neoplasm. **(C)** The bronchoalveolar lavage fluid is composed of inflammatory cells with few heteromorphic cells. **(D)** The pathologic evaluation suggests hepatoid adenocarcinoma of the lung.

the therapeutic response. The results presented that the tumor shrinks to 5.3 cm, and the distance of the tumor from the hilar area is increased (Figure 4A–D). Additionally, the patient underwent the left upper lobectomy after the multi-disciplinary team discussion. The entire tumor was solid with a grey-white cross-section surface. An intraoperative frozen section was assessed. There was suspected HAC in the lung, and all margins were reported negative. Detailed postoperative histopathological examination demonstrated mass lesions in the lung with abundant HAC tumor cells accompanied by partial acinar adenocarcinoma tissues (approximately 30%) and 7 of 27 lymph nodes positive for metastatic disease (Figure 5A–D). IHC showed that HAC in the lung is positive for CEA, CK7, E-Cad, NapsinA, SP-B, TTF1, Hepatocyte, D-PAS, PAS, P53, and β -catenin and negative for P40, P63, PD-1, AFP, and Glypican-3 (Figure 6A–E). Additionally, the proliferation index by Ki-67 staining is 70%, which may indicate a poor prognosis in patients with HAL (Figure 6F). Finally, the clinicopathological diagnosis showed that the mass in the right lung is HAC. The postoperative course was uncomplicated, and the patient was discharged on the 8th postoperative day.

The neoadjuvant chemotherapy has improved the progression of HAL, but the tumor was accompanied by lymph node metastasis. Postoperative chemotherapy is recommended to the patient as systemic therapy by oncologists and thoracic surgeons. Twenty-eight days after the surgery, the patient accepted regular adjuvant chemotherapy with albumin-bound paclitaxel plus cisplatin for four cycles. The tumor biomarkers dropped dramatically after the surgery and gradually decreased to the normal range after the postoperative chemotherapy. The patient succumbed to disease 13 months after the surgery.

Discussion

Lung cancer is one of the most common malignant tumors worldwide, and its incidence is increasing.^{54,55} Adenocarcinoma is the most frequent histological subtype in primary lung cancers.⁵⁵ HAC, a kind of extrahepatic adenocarcinoma with microscopic features remarkably similar to HCC, was first reported by Corlin et al⁵⁶ in 1972 and first conceptualized by Ishikura et al¹⁵ in 1990. HAC occurs almost anywhere in extrahepatic organs, and the most common location is the gastrointestinal tract.^{10,57} However, HAC arising from the lung is an extremely rare histological subtype,

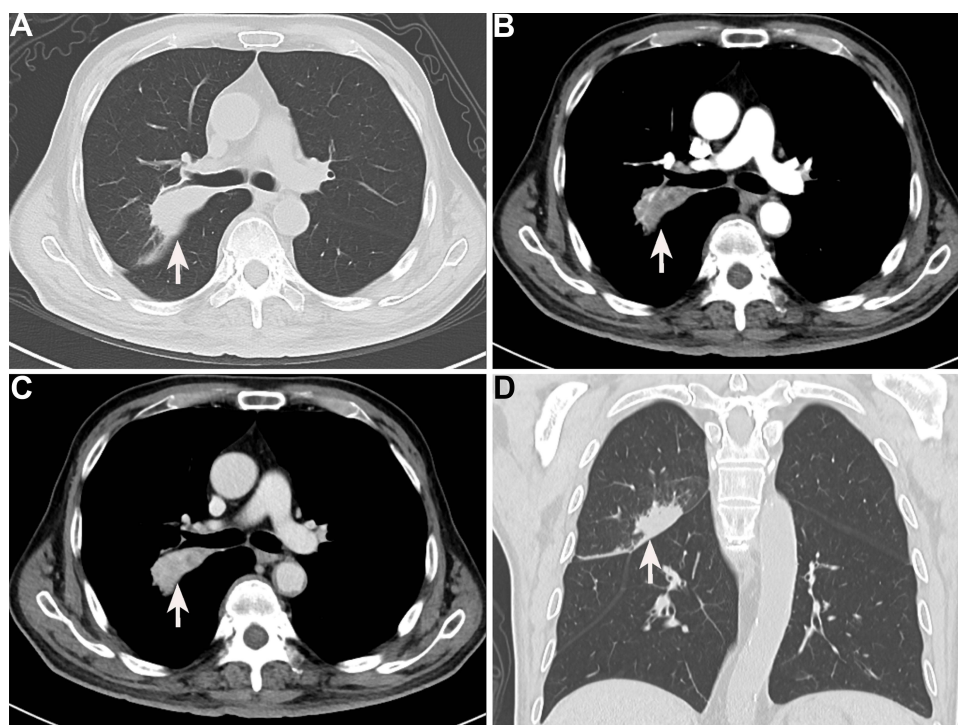

Figure 4 Enhanced computed tomography findings of the chest after chemotherapy (white arrow). A significant decrease in the size of the lesions in plain chest CT (A), arterial phase (B), venous phase (C), and coronal sections (D).

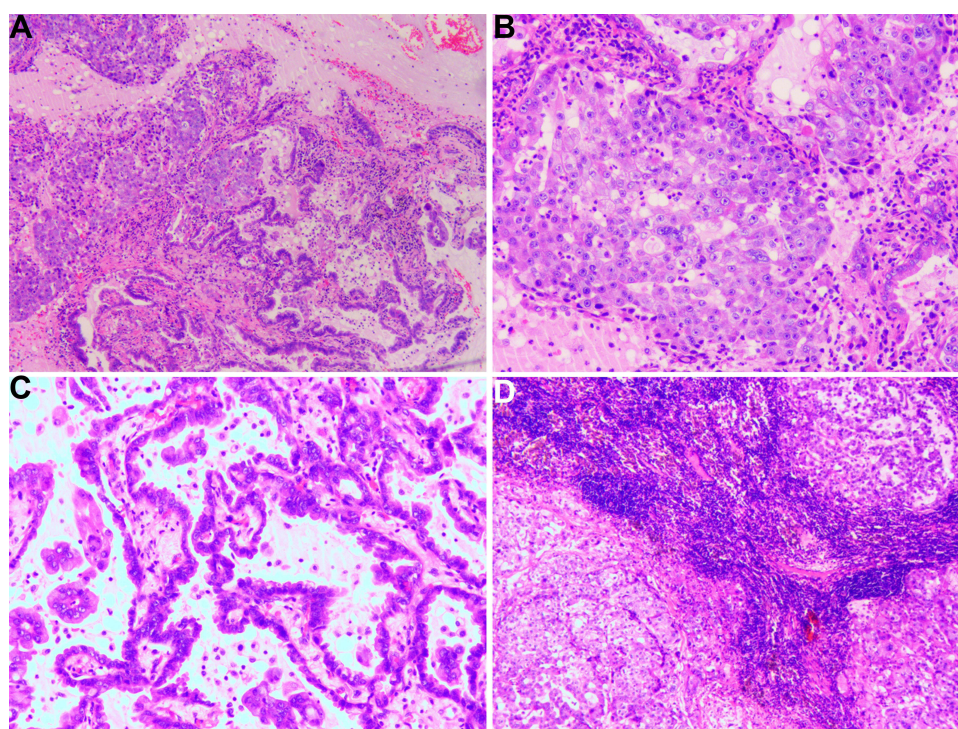

Figure 5 The pathological findings of the resected pulmonary mass. (A) The mass combines two components, including hepatoid adenocarcinoma (HAC) of the lung and lung adenocarcinoma. (B) The pathological results of pulmonary hepatoid adenocarcinoma. The cytoplasm of tumor cells is abundant, and nuclei are markedly enlarged with prominent eosinophilic nucleoli. The individual neoplastic cells resemble hepatocytes. (C) The pathological results of lung adenocarcinoma. The tumor cells show acinar, micropapillary, and papillary with significant atypia. (D) The lymph nodes show HAC cells metastasis.

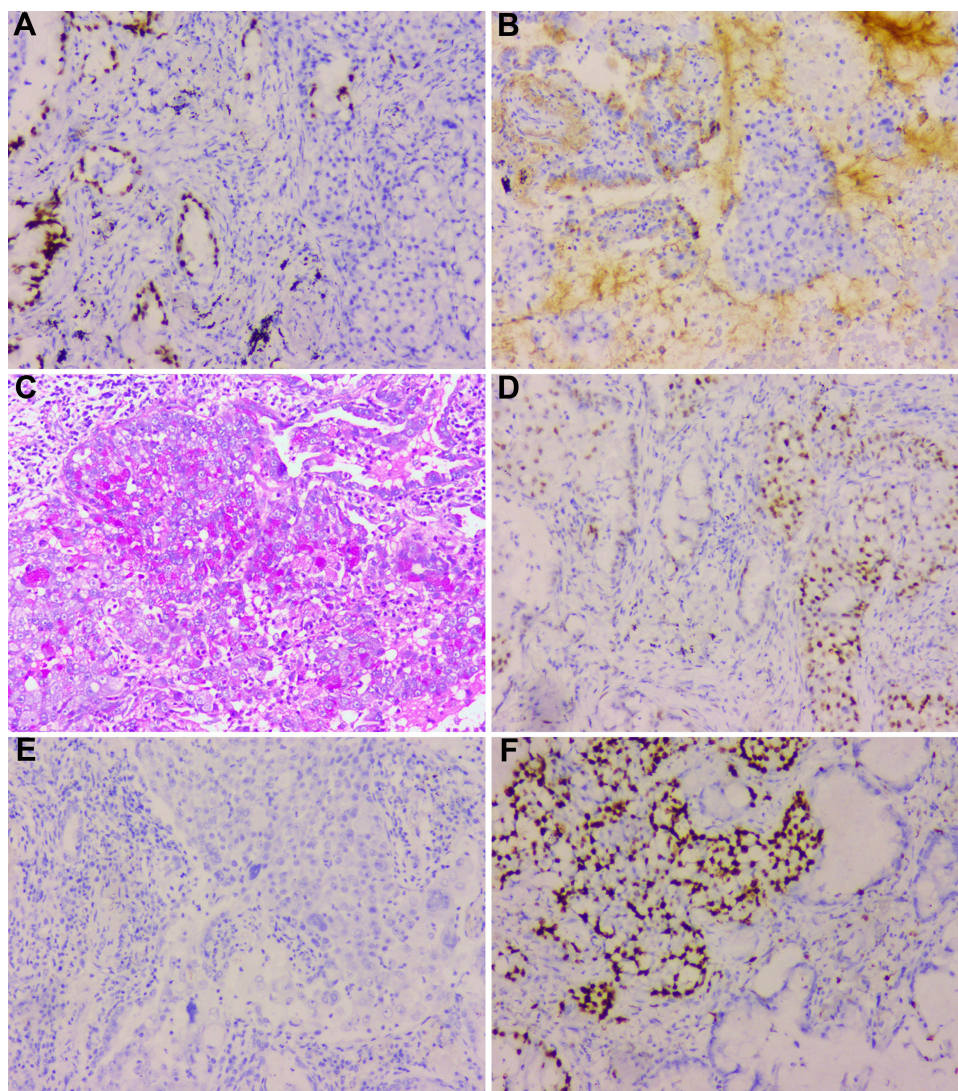

Figure 6 The immunohistochemistry results of hepatoid adenocarcinoma. The hepatoid adenocarcinoma of the lung of our patient is positive for TTF1 (A), SP-B (B), PAS (C), and P53 (D) and negative for AFP (E). (F) The proliferation index by Ki-67 staining is above 70%.

with an incidence of 2.3% of all HACs.² Hence, there is a need to better understand the potential prognostic indicator and molecular pathogenesis of this disease based on limited case reports.

Clinicopathologic Part

The 49 cases of HAL comprise 42 males (42/49, 85.7%) and 7 females (6/47, 14.3%), with a male-to-female ratio of 7:1, which is similar to squamous cell carcinoma of the lung with an obvious male predilection. Additionally, HAL is usually diagnosed in middle to old age, with all reported cases ranging from 36 to 82 years (median age: 61 years, interquartile range: 53–67). The tumor size in all reported cases ranges between 1.0 to 20.0 cm, with a median of 6.0 cm (interquartile range: 4.4–7.9). The tumor is commonly located in the right lung (32/49, 65.3%), including 8 cases in the right lower lobe, 2 cases in the right middle lobe, and 22 cases in the right upper lobe, followed by the left lung (14/49, 28.6%), including 4 cases in the left lower lobe, 7 cases in the left upper lobe, and 1 case unknown. These data indicate that HAL may be more common in the right lung. HAL is usually solitary and unilateral; however, multifocal and bilateral involvement have also been reported.^{13,16} According to the reports of HAL, the prognosis of HAL is dismal, with a median OS of 16.0 months.⁵⁸

The clinical symptoms and imaging findings of HAL are often non-specific and similar to common lung cancer, which is associated with the primary site and size of the mass. As previously reported, most patients with HAL have a history of smoking (32/49, 65.3%), and the most common symptom of HAL is cough (17/49, 34.7%), followed by chest pain (8/49, 16.3%), dyspnea (7/49, 14.3%), and weight loss (6/49, 12.2%). The characteristics of physical examination and imaging are unspecific and similar to other lung cancers. In laboratory examinations, elevated AFP may provide some indications for the clinical diagnosis of HAL. However, of the 49 reported cases, only 26 (26/49, 53.1%) display elevated AFP levels, and 23 cases show a normal or undetectable AFP level. These findings are compatible with the opinions of Pasricha et al¹² and Haninger et al¹⁷ that elevated AFP is not necessary for the diagnosis of HAL. There is no doubt that the high serum AFP levels are related to tumor cell activity and often significantly decline after effective treatment of the primary tumor.^{18–20}

Without distinct features, HAL is always confused with other types of lung cancers, such as lung adenocarcinoma, pulmonary squamous cell carcinoma, and small-cell lung carcinoma. Therefore, the accurate diagnosis of HAL is difficult and often depends on histopathological examination and immunohistochemical features. HAL, a rare subtype of non-small cell lung carcinomas, possesses unique histological and morphological features.⁵⁹ HAL can masquerade as a metastatic lung tumor from primary HCC in morphological and functional features, as shown in the present case. Haninger et al¹⁷ proposed two criteria for diagnosing HAL: (1) The tumor tissues can contain an intermingling of neuroendocrine carcinoma, signet-ring cells, papillary adenocarcinoma, typical acinar, or pure HAC tissues. (2) AFP expression is not mandatory for diagnosis as long as other markers of hepatic differentiation are expressed.

Although IHC plays a significant role in distinguishing HAL from metastatic HCC, no consensus exists on the immunostaining patterns for diagnosing HAL. Haninger et al¹⁷ have reported 5 HAL cases and demonstrated that CK8, HEA 125, and MOC31 are always positive in HAL (5/5 patients, 100%) and negative in HCC; CK18, HepPar1, and TTF-1 are always positive in HAL (5/5 patients, 100%) and HCC; CK7 and CEA are often positive in HAL (3/5 patients, 60%) and negative in HCC. These findings are in accordance with immunostaining patterns reported by Pasricha et al¹² who have revealed that TTF-1 and Hep Par 1 immunoexpression are found in both HCC and HAL tissues, but CK7 and EMA are usually positive in HALs and negative in HCC. However, for our patient, HAC in the lung is positive for CEA, CK7, E-Cad, NapsinA, SP-B, TTF1, Hepatocyte, D-PAS, PAS, P53, and β -catenin and negative for P40, P63, PD-1, AFP, and Glypican-3.

Currently, the standardized treatment guidelines for HAL have not been well established due to limited treatment experience. Additionally, most treatment options for this malignant tumor follow the management protocols used for treating classical non-small cell lung carcinomas. Radical surgery of the tumor and lymph nodes is recommended for all HAL cases if imaging findings confirm that R0 resection (complete resection) of the tumor is feasible. Subsequent chemoradiotherapy and surgery are considered necessary for advanced tumors.^{17,18} In the present literature review, more than half of HAL cases underwent radical surgery of the mass and lymph nodes (29/49, 59.2%) and achieved a favorable prognosis. However, surgical treatment is not always available due to its extensive vascular and lymphatic invasions and frequent metastasis to other organs.^{21–23} Li et al²⁴ have reported a novel therapeutic method for advanced unresectable HAL by radiofrequency ablation and also achieved a favorable prognosis. Additionally, whether neoadjuvant chemotherapy should be a significant part of the primary treatment of primary HAL is unclear, but it may increase the possibility of R0 resection and contribute to long-term survival,²⁵ which is also evident in our patient.

Predictors of Survival

The prognosis of HAL is generally worse than that of other malignant tumors in the lung. As previously reported, a total of 46 HAL patients with complete survival information were included in the K-M analysis. The survival time of HAL varies from 0.4 to 108 months, with a median survival time of 12.5 months (interquartile range: 6.0–24.0 months), and 1- and 3- year OS rates are 50.0% and 17.4% (Figure 7A). The MST of patients with early (T1+T2, n = 17) and advanced HAL (T3+T4, n = 28) are 15.0 and 12.0 months, respectively, without significant differences ($p = 0.173$, Figure 7B). Similarly, there are no significant difference in OS rates between young (age ≤ 61 , n = 23) and older (age > 61 , n = 23) HAL patients ($p = 0.188$, Figure 7C). Previous literature has reported that female patients not only have a low incidence rate but also seem to have a better prognosis.¹⁷ Estrogen protection may contribute to a better prognosis for female

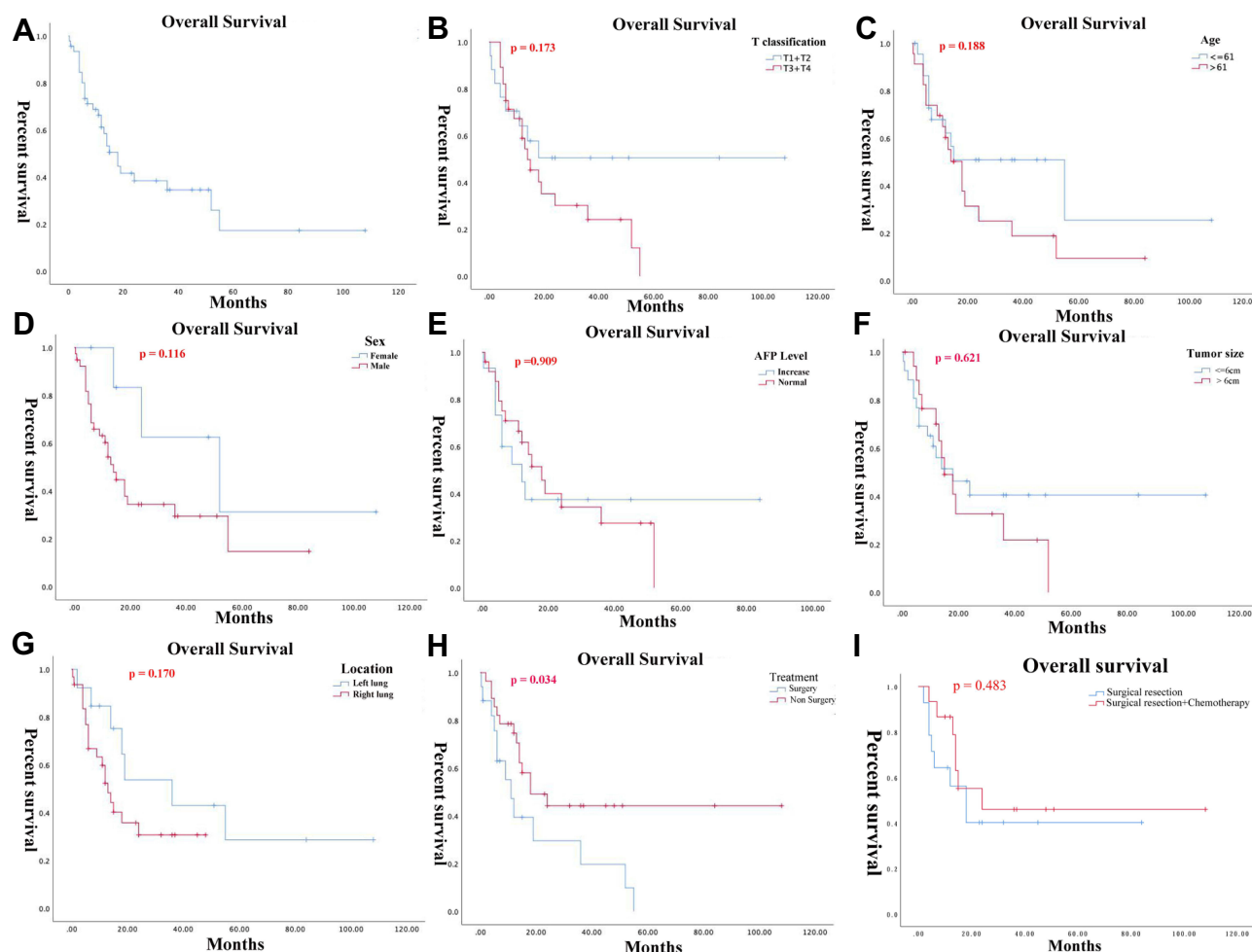

Figure 7 Kaplan-Meier survival curves of patients with hepatoid adenocarcinoma of the lung in different clinicopathological subgroups. (A) Overall survival of all patients with HAL. (B) Overall survival according to the T classification (T1+T2 vs T3+T4). (C) Overall survival according to the age of patients (≤ 61 years vs > 61 years). (D) Overall survival according to the gender of patients (male vs female). (E) Overall survival according to the serum AFP levels (increase vs normal). (F) Overall survival according to the maximal tumor size (≤ 6.0 cm vs > 6.0 cm). (G) Overall survival according to the tumor localization (left lung vs right lung). (H) Overall survival according to the therapeutic method (surgery vs non-surgery). (I) Overall survival according to the therapeutic method (surgery vs surgery + chemotherapy).

patients, but the exact mechanism is still unknown. In the present review, it is worth noting that the MST of male ($n = 39$) and female ($n = 7$) patients are 12.0 and 24.0 months, respectively. Unfortunately, the better prognosis of female HAL patients has not been confirmed in the present review ($p = 0.116$, Figure 7D), which may be due to an insufficient sample size. Thus, more cases and clinical evidence are required to confirm these findings. Research has revealed that elevated AFP level, vascular and lymphatic invasions and metastasis to other organs in HAL patients predict poor prognosis.²⁶ However, our results showed that the serum AFP level before treatment has no significant effect on the prognosis ($p = 0.909$, Figure 7E). Compared with the tumor sizes of ≤ 6 cm subgroup, there are no significant differences in the prognosis of the tumor sizes > 6 cm group ($p = 0.621$, Figure 7F). Although statistically insignificant ($p = 0.170$), the HAL located in the right lung may have a better prognosis than HAL located in the left lung, with MST of 18 months and 12 months, respectively (Figure 7G). Moreover, results suggest that radical surgery could significantly improve the survival of HAL patients ($p = 0.034$, Figure 7H). Although not statistically significant ($p = 0.483$), combined chemotherapy can improve survival compared to single radical surgery (Figure 7I).

In order to gain potential prognostic indicators for HAL patients, a Cox proportional hazards regression analysis was conducted for 47 HAL patients with effective survival data (Table 2). The results showed that surgical resection (HR 0.29, 95% CI: 0.10–0.79, $p = 0.016$) could significantly improve the prognosis of HAL patients. However, the age (HR 1.82, 95% CI: 0.68–4.91, $p = 0.23$) and gender (HR 2.15, 95% CI: 0.48–9.73, $p = 0.32$) of patients, tumor location (HR

Table 2 The Cox Proportional Hazards Regression Analysis for Various Clinicopathological Parameters

Clinicopathological Parameters	HR	95% CI	p-value
Surgical resection	0.29	0.10–0.79	0.016
Age	1.82	0.68–4.91	0.230
Gender	2.15	0.48–9.73	0.320
Tumor location	3.48	0.98–12.31	0.050
Tumor sizes	1.00	0.33–3.06	0.990
Serum AFP levels	1.08	0.40–2.92	0.890
T classification	1.06	0.36–3.18	0.910

Abbreviations: HR, Hazard Ratio; AFP, Alpha fetoprotein; CI, Confidence interval.

3.48, 95% CI: 0.98–12.31, $p = 0.05$), tumor sizes (HR 1.00, 95% CI: 0.33–3.06, $p = 0.99$), serum AFP levels (HR 1.08, 95% CI: 0.40–2.92, $p = 0.89$), and T classification (HR 1.06, 95% CI: 0.36–3.18, $p = 0.91$) have no significant effect on their prognosis.

Exploration of Potential Mechanism

Primary HAL is an extremely rare tumor whose molecular mechanisms and genetic characteristics remain unclear. Although HAL has been reported for more than 50 years and conceived for 31 years, mainly single cases are reported, and research on the molecular mechanism and genomic profiling of HAL is scarce. Ishikura et al¹⁵ argued that the aberrant differentiation process may lead to the differentiation of certain adenocarcinomas tissues in the lung into hepatocytes because the respiratory system below the throat is similar to the liver and gastrointestinal tract and develops in the anterior intestine of the embryonic primitive digestive tract. Over time, a small amount of HACs was also found in organs that did not develop from the original digestive tract, such as endometrium⁶⁰ and adrenal glands.^{61,62}

Recently, further understanding of the molecular mechanism of tumor biology has led to the development of tumor molecular targeted therapy, which exhibits improved target selectivity and decreased toxicity. A previous publication has reviewed that EGFR, ALK, ROS1, PD-L1, BRAF, HER2, KRAS, MET, RET, and FAT1 may be associated with the occurrence of HAL based on whole-genome sequencing analysis²⁴ (Table 3). Furthermore, in addition to FAT1, other driver genes were detected as wild type.²⁴ To better understand the biologic properties and potential therapeutic targets of this rare tumor, we utilized these potential oncogenes to further explore the biologic mechanisms of tumorigenesis based on several bioinformatics databases. Firstly, a protein-protein interaction (PPI) network was constructed with the STRING⁶³ (<https://string-db.org/>) database to analyze the potential interactions among these oncogenes. The constructed PPI network includes a total of 10 nodes and 32 edges with a local clustering coefficient of 0.901 (Figure 8A). According to the results of GeneMania⁶⁴ (<http://genemania.org/>), the oncogenes in the major classified functions of HAL are protein

Table 3 The Information of Hepatoid Adenocarcinoma of the Lung (HAL)-Related Oncogene from Previous Articles

Genes	Original Name	Cytoband	Exon Count
EGFR	Epidermal growth factor receptor	7p11.2	31
ALK	ALK receptor tyrosine kinase	2p23.2-p23.1	29
ROS1	ROS proto-oncogene 1, receptor tyrosine kinase	6q22.1	46
PD-L1	CD274 molecule	9p24.1	7
BRAF	B-Raf proto-oncogene, serine/threonine kinase	7q34	23
HER2 (ERBB2)	Human epithelial growth factor receptor 2	17q12	35
KRAS	KRAS proto-oncogene, GTPase	12p12.1	6
MET	MET proto-oncogene, receptor tyrosine kinase	7q31.2	24
RET	Ret proto-oncogene	10q11.21	20
FAT1	FAT atypical cadherin 1	4q35.2	29

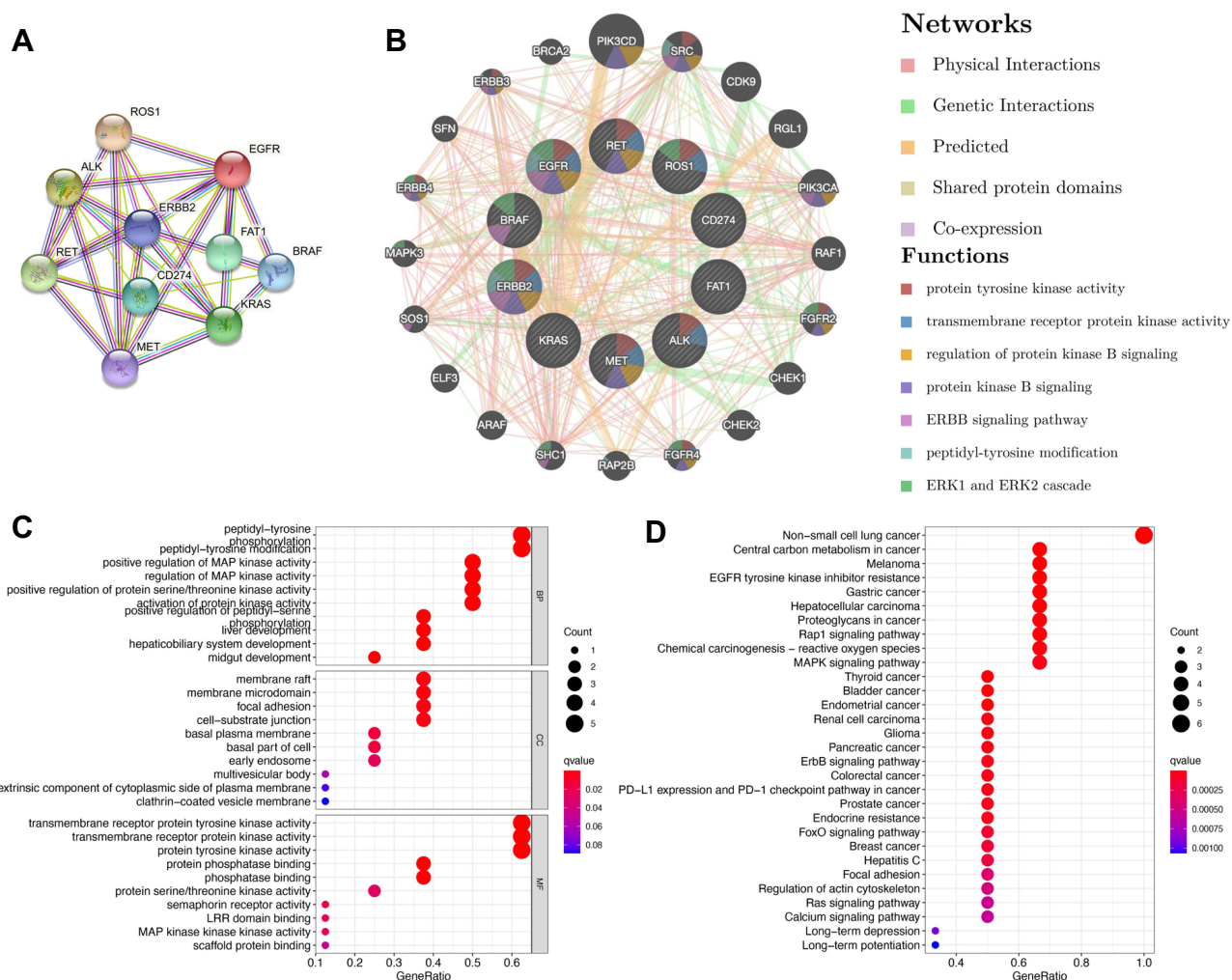

Figure 8 Potential biological functions of genes related to hepatoid adenocarcinoma of the lung. (A) Protein-protein interaction network for HLA-related genes using STRING. (B) Protein-function interaction network for HLA-related genes using GeneMANIA. (C) Gene Ontology functional enrichment for HLA-related genes. (D) Kyoto Encyclopedia of Genes and Genomes pathway for HLA-related genes.

tyrosine kinase activity, transmembrane receptor protein kinase activity, regulation of protein kinase B signaling, protein kinase B signaling, ERBB signaling pathway, peptidyl-tyrosine modification, and ERK1 and ERK2 cascades (Figure 8B). Subsequently, TRRUST⁶⁵ (version 2, <https://www.grnpedia.org/trrust/>) was used to investigate the potential transcription factor targets of these oncogenes. Transcription factors, including YBX1, TFAP2C, PGR, VDR, TFAP2A, ESR1, YY1, AR, SP1, and TP53, were predicted to be the potential targets of these oncogenes (Table 4). In order to better understand the functions of these potential oncogenes, Gene Ontology (GO) and Kyoto Encyclopedia of Genes and Genomes (KEGG) distribution analyses were performed using the R Software. The results showed that the functional ontologies of these potential oncogenes in biological processes are mainly enriched in peptidyl-tyrosine phosphorylation, peptidyl-tyrosine modification, and positive regulation of MAP kinase activity (Figure 8C). For the category of cellular component, these potential oncogenes primarily cluster in membrane rafts, membrane microdomain, and focal adhesions. The functional ontologies of these potential oncogenes in molecular function are mainly enriched in transmembrane receptor protein tyrosine kinase activity, transmembrane receptor protein kinase activity, and protein tyrosine kinase activity (Figure 8C). In addition, the KEGG pathway enrichment analysis also demonstrated that these potential oncogenes are significantly enriched in the typical pathways of non-small cell lung cancer, central carbon metabolism in cancer, and HCC (Figure 8D). These results suggested that top significantly clustered GO function enrichment and KEGG pathways may serve important biological roles in the initiation and progression of HLA, providing new insights into the progression and potential immunotherapeutic pathways for HLA patients.

Table 4 Key Regulated Factor of Hepatoid Adenocarcinoma of the Lung (HAL)-Related Genes

	Key TF	Description	Overlapped Genes	P-value	FDR
1	YBX1	Y box binding protein 1	EGFR, ERBB2, MET	4.32E-07	4.32E-06
2	TFAP2C	Transcription factor AP-2 gamma (activating enhancer binding protein 2 gamma)	ERBB2, RET	1.14E-05	5.68E-05
3	PGR	Progesterone receptor	EGFR, ERBB2	7.53E-05	2.51E-04
4	VDR	Vitamin D (1,25- dihydroxyvitamin D3) receptor	EGFR, ERBB2	2.15E-04	5.38E-04
5	TFAP2A	Transcription factor AP-2 alpha (activating enhancer binding protein 2 alpha)	EGFR, ERBB2	6.16E-04	1.18E-03
6	ESR1	Estrogen receptor 1	EGFR, RET	7.06E-04	1.18E-03
7	YY1	YY1 transcription factor	EGFR, ERBB2	1.01E-03	1.32E-03
8	AR	Androgen receptor	EGFR, ERBB2	1.05E-03	1.32E-03
9	SP1	Sp1 transcription factor	EGFR, ERBB2, MET	1.64E-03	1.82E-03
10	TP53	Tumor protein p53	EGFR, MET	3.23E-03	3.23E-03

Abbreviations: TF, transcription factor; EGFR, Epidermal growth factor receptor; ERBB2, Erb-b2 receptor tyrosine kinase 2; MET, MET proto-oncogene, receptor tyrosine kinase; RET, ret proto-oncogene; FDR, False discovery rate.

Literature review suggests that many gene mutations are implicated in the pathogenesis of neoplasms.⁶⁶ Li et al²⁴ found that the FAT1 gene is mutated in HAL tissues, with the mutation forms at c.3940T (Thymine)>A (Adenine). Because of the similarities of the tissue characteristics and pathologies of HLA, HCC, and lung adenocarcinoma (LUAD), the potential biological mechanisms of liver hepatocellular carcinoma (LIHC) and LUAD were discussed and compared together in this study. The cBioPortal database was used to explore the gene mutation information of FAT1 in LIHC (data from TCGA, PanCancer Atlas with 372 patients) and LUAD (data from TCGA, PanCancer Atlas with 566 patients). The FAT1 is altered in 12.37% of 566 cases and 4.84% of 372 cases in the sequencing data from TCGA-LUAD and TCGA-LIHC samples, respectively (Figure 9A). In addition, we found that missense mutation is the main type of mutated FAT1 in TCGA-LUAD, while deep deletion is the main type of mutated FAT1 in TCGA-LIHC (Figure 9B). EGFR is a potential cancer therapy target. Methods to inhibit EGFR activity and associated signal transduction have been intensively studied in several human malignant tumors, including HCC and LUAD. Thus, we explored the correlation between mutated FAT1 and EGFR expression in HCC and LUAD tissues through the cBioPortal database (Figure 9C and D). Furthermore, the expression levels of FAT1 were explored using GEPIA2⁶⁷ (<http://gepia2.cancer-pku.cn/#index>). Results showed that FAT1 is significantly up-expressed in LIHC and LUAD tissues with the $p < 0.05$ and log FC (fold change) = 0.585 as the significance threshold. (Figure 9E). Additionally, immunohistochemical staining was used to assess FAT1 expression level in normal liver and liver tumor tissues as well as normal lung and lung tumor tissues using Human Protein Atlas database (Figure 9F). Furthermore, we assessed the relationship of FAT1 expression with OS and relapse-free survival of HCC or LUAD patients. K-M curves display that high expression of FAT1 is related to shorter OS ($p = 0.0078$, HR = 1.5) of lung cancer patients (Figure 9G).

Genetic mutations influence the clinical and drug responses to chemotherapy treatment, targeted therapy treatment, and immunotherapy. It is necessary to investigate the potential therapeutic agents and explore the underlying molecular mechanisms for HAL patients. Therefore, we evaluated the role of mutated FAT1 on chemotherapy or targeted therapy drug sensitivity and drug resistance of cancer cell lines from the GDSC⁶⁸ (<https://www.cancerrxgene.org/>) dataset based on pan-cancer datasets. The results showed drug sensitivity toward Afatinib, Gefitinib, and MCT4_1422 (negative correlation with IC50) (Figure 9H) and drug resistance toward A-770041, NVP-TAE684, and Dasatinib (positive correlation with IC50) (Figure 7H). The chemical formulas of Afatinib and Gefitinib are $C_{24}H_{25}ClFN_5O_3$ and $C_{22}H_{24}ClFN_4O_3$, respectively, and their structural formulas are shown in Figure 9I and J. These results indicated that the mutated FAT1 may represent a potential therapeutic target and mediate the sensitivity to chemotherapy for patients with HAL.

Targeted therapy and immunotherapy are potential emerging therapeutic approaches for the treatment of several malignant tumors in recent years. Mounting evidence from studies has demonstrated that EGFR is expressed in most non-small cell lung carcinomas.^{69,70} Importantly, tyrosine kinase inhibitors (TKIs) targeting the kinase domain of EGFR

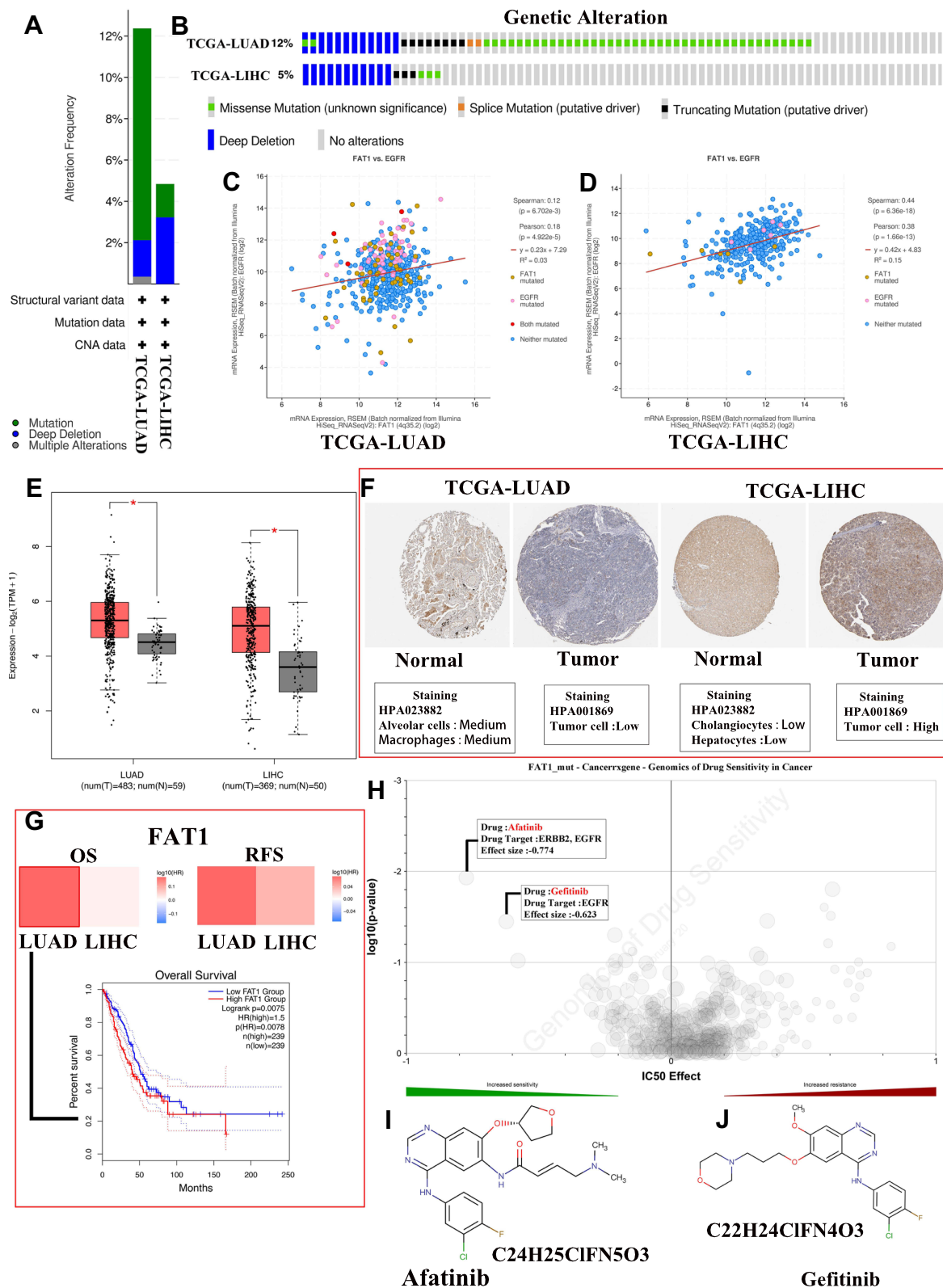

Figure 9 Comprehensive analysis of mutated FAT1. (A) The alteration frequency with mutation type in liver hepatocellular carcinoma (LIHC) and lung adenocarcinoma (LUAD). (B) Summary of alterations in FAT1 expression in LIHC and LUAD. (C and D) Correlation between FAT1 mutation and EGFR mutation in LUAD (C) and LIHC (D). (E) Differential expression levels of FAT1 in LIHC and LUAD, $*p < 0.05$. (F) Immunohistochemical staining for FAT1 in normal liver and lung tissues as well as LIHC and LUAD tissues using Human Protein Atlas database. (G) The prognostic value of FAT1 in LIHC and LUAD patients. (H) Genomics of cancer drug sensitivity. (I and J) The chemical formula and structural formula of Afatinib (I) and Gefitinib (J).

have shown significant therapeutic efficacy in patients with EGFR mutations. Interestingly, EGFR mutations are also discovered in patients with HAL and respond to TKI therapy.² Furthermore, our findings also suggested that HLA may be sensitive to the therapeutic effects of EGFR target-related drugs, such as Afatinib and Gefitinib. Platinum-based doublet chemotherapy and Sorafenib have also been used in HAL patients with wild-type EGFR and have shown a favorable prognosis.²⁷ More molecular profiling of HAL is required to explore the therapeutic efficacy of targeted therapy with a TKI in HAL patients. KRAS mutation is another driver mutation found in HAL patients.¹⁶ KRAS has been considered undruggable tumor-related driver mutation in the past three decades,⁷¹ despite its well-recognized significance in the initiation and progression of lung cancer and continuous efforts to discover RAS-targeted anticancer therapies.

Programmed cell death protein 1/programmed cell death ligand 1 (PD-1/PD-L1) is a significant immune checkpoint modulatory signaling pathway that inhibits T cell activation by regulating Ras-Raf-MEK-ERK and PI3K-AKT axis.⁷² Tumor-associated immune cells and tumor microenvironment play a crucial role in the initiation and progression of various tumors. Immunotherapy based on the altered status of immune surveillance is emerging as the most promising cancer treatment strategy. Chen et al¹⁶ have reported that anti-PD-1 therapy is well-tolerated in HAL patients harboring a KRAS mutation. As a result, the patient with an unresectable HAL achieves a long-term survival benefit (OS: 52 months). Additionally, according to studies by Pasricha et al¹² most HAL cases (4/6 patients) are positive for PD-L1 in immunohistochemical stains, and 2 cases are confirmed to have tumor proportion score of >50%. Interestingly, though the expression of PD-L1 is negative in IHC, anti-PD-L1 therapy may also show a promising response in clinical treatment.²⁸ These results indicated that HAL patients may present a potential sensitivity to immunotherapy. However, more cases and clinical evidence are required to confirm these findings.

There are some limitations of the study. Firstly, the studies included were retrospective small-size studies, which means the argumentation intensity may not be strong enough, and only a hypothesis can be generated. We hope that there will be more large-scale RCTs in the future. Secondly, molecular mechanism and functions of potential oncogenes were under-researched.

Conclusions

In conclusion, HAC arising from the lung is a rare and aggressive extrahepatic adenocarcinoma that is extremely challenging to accurately diagnose preoperatively due to its histological features resemblance to metastatic HCC. Chemotherapy combined with surgical resection may prolong the survival of patients with HAL. We discussed the potential biological mechanisms based on the previously published studies and bioinformatics databases. These findings may raise some critical points worthy of further exploration.

Abbreviations

HAL, Hepatoid adenocarcinoma of lung; HAC, Hepatoid adenocarcinoma; HCC, hepatocellular carcinoma; K-M, Kaplan-Meier; LUAD, lung adenocarcinoma; AFP, α -fetoprotein; PRISMA, Preferred Reporting Guidelines for Systematic Reviews and Meta-Analysis; OS, overall survival; CA, Carbohydrate antigen; CYFRA21-1, Cytokeratin-19-fragment; SCC, squamous cell carcinoma; CEA, Carcinoembryonic antigen; CT, computed tomography; EBUS-TBNA, endobronchial ultrasound-guided transbronchial needle aspiration; FNA, fine-needle aspiration; MDT, multi-disciplinary team; IHC, immunohistochemistry; MST, median survival time; BP, biological processes; CC, cellular component; MF, molecular function; LIHC, liver hepatocellular carcinoma; FC, fold change; RFS, relapse free survival; EGFR, Epidermal growth factor receptor; TKIs, tyrosine kinase inhibitors; PD-1/PD-L1, Programmed cell death protein 1/programmed cell death ligand 1; TPS, Tumor proportion score; GO, Gene Ontology, KEGG, Kyoto Encyclopedia of Genes and Genomes.

Consent

Written permission to publish this case report was obtained from the patient.

Acknowledgments

The authors acknowledge the support of the Department of Radiology at Shulan (Hangzhou) Hospital Affiliated to Zhejiang Shuren University Shulan International Medical College.

Author contributions

All authors made substantial contributions to conception and design, acquisition of data, or analysis and interpretation of data; took part in drafting the article or revising it critically for important intellectual content; agreed to submit to the current journal; gave final approval of the version to be published; and agree to be accountable for all aspects of the work.

Funding

There was no funding for this paper.

Disclosure

The authors declare that they have no competing interests.

References

- Grossman K, Beasley MB, Braman SS. Hepatoid adenocarcinoma of the lung: review of a rare form of lung cancer. *Respir Med*. 2016;119:175–179. doi:10.1016/j.rmed.2016.09.003
- Chen HF, Wang WX, Li XL, et al. Hepatoid adenocarcinoma of the lung with EGFR mutation and the response to tyrosine kinase inhibitors. *J Thorac Oncol*. 2019;14(10):e217–e219. doi:10.1016/j.jtho.2019.04.032
- Yang K, Jiang H, Li Q. Primary pulmonary hepatoid adenocarcinoma: a case report and review of the literature. *Medicine*. 2019;98(14):e15053. doi:10.1097/md.00000000000015053
- Murakami T, Yao T, Mitomi H, et al. Clinicopathologic and immunohistochemical characteristics of gastric adenocarcinoma with enteroblastic differentiation: a study of 29 cases. *Gastric Cancer*. 2016;19(2):498–507. doi:10.1007/s10120-015-0497-9
- Ishikura H, Scully RE. Hepatoid carcinoma of the ovary. A newly described tumor. *Cancer*. 1987;60(11):2775–2784. doi:10.1002/1097-0142(19871201)60:11<2775::aid-cnrcr2820601130>3.0.co;2-s
- Hoshida Y, Nagakawa T, Mano S, Taguchi K, Aozasa K. Hepatoid adenocarcinoma of the endometrium associated with alpha-fetoprotein production. *Int J Gynecol Pathol*. 1996;15(3):266–269. doi:10.1097/00004347-199607000-00012
- Hwang JH, Song SH, Kim YH, et al. Primary hepatoid adenocarcinoma of the endometrium with a high alphafetoprotein level. *Scott Med J*. 2011;56(2):120. doi:10.1258/smj.2011.011100
- Friedman P, Lai JP. Liver metastasis of urothelial carcinoma with hepatoid features: an unusual morphological finding. *Anticancer Res*. 2017;37(2):801–804. doi:10.21873/anticancer.11380
- Yang C, Sun L, Lai JZ, et al. Primary hepatoid carcinoma of the pancreas: a clinicopathological study of 3 cases with review of additional 31 cases in the literature. *Int J Surg Pathol*. 2019;27(1):28–42. doi:10.1177/1066896918783468
- Wang Y, Sun L, Li Z, et al. Hepatoid adenocarcinoma of the stomach: a unique subgroup with distinct clinicopathological and molecular features. *Gastric Cancer*. 2019;22(6):1183–1192. doi:10.1007/s10120-019-00965-5
- Metzgeroth G, Ströbel P, Baumbusch T, Reiter A, Hastka J. Hepatoid adenocarcinoma - review of the literature illustrated by a rare case originating in the peritoneal cavity. *Onkologie*. 2010;33(5):263–269. doi:10.1159/000305717
- Pasricha S, Grover S, Kamboj M, et al. Hepatoid adenocarcinoma of lung: a diagnostic challenge - series of six cases with histopathological, predictive molecular and PD.L1 assessment. *Indian J Pathol Microbiol*. 2021;64(1):128–131. doi:10.4103/ijpm.Ijpm_334_20
- Chen JX, Lyu LL, Zhu WH, Chen XY, Zheng L. Hepatoid adenocarcinoma of the lung accompanied with multiple systemic metastases. *Chin Med J*. 2020;134(2):237–238. doi:10.1097/cm9.0000000000000963
- Liberati A, Altman DG, Tetzlaff J, et al. The PRISMA statement for reporting systematic reviews and meta-analyses of studies that evaluate healthcare interventions: explanation and elaboration. *BMJ*. 2009;339:b2700. doi:10.1136/bmj.b2700
- Ishikura H, Kanda M, Ito M, Nosaka K, Mizuno K. Hepatoid adenocarcinoma: a distinctive histological subtype of alpha-fetoprotein-producing lung carcinoma. *Virchows Arch A Pathol Anat Histopathol*. 1990;417(1):73–80. doi:10.1007/bf01600112
- Chen L, Han X, Gao Y, et al. Anti-PD-1 therapy achieved disease control after multilane chemotherapy in unresectable KRAS-positive hepatoid lung adenocarcinoma: a case report and literature review. *Onco Targets Ther*. 2020;13:4359–4364. doi:10.2147/ott.S248226
- Haninger DM, Kloecker GH, Bousamra IM, Nowacki MR, Slone SP. Hepatoid adenocarcinoma of the lung: report of five cases and review of the literature. *Mod Pathol*. 2014;27(4):535–542. doi:10.1038/modpathol.2013.170
- Motooka Y, Yoshimoto K, Semba T, et al. Pulmonary hepatoid adenocarcinoma: report of a case. *Surg Case Rep*. 2016;2(1):1. doi:10.1186/s40792-016-0129-6
- Okunaka T, Kato H, Konaka C, Yamamoto H, Furukawa K. Primary lung cancer producing alpha-fetoprotein. *Ann Thorac Surg*. 1992;53(1):151–152. doi:10.1016/0003-4975(92)90778-3
- Valentino F, Torchio M, Morbini P, Danova M. Synchronous presentation of hepatoid alpha-fetoprotein-producing lung cancer and colorectal adenocarcinoma. *Tumori*. 2012;98(5):130e–134e. doi:10.1700/1190.13214
- Fornasa F. Soft-tissue localization of hepatoid adenocarcinoma: first case report. *Case Rep Oncol*. 2010;3(2):212–217. doi:10.1159/000317419
- Papatsimpas G, Kamposioras K, Goula K, et al. Hepatoid pancoast tumor. A case report and review of the literature. *Lung Cancer*. 2012;77(2):239–245. doi:10.1016/j.lungcan.2012.05.102
- Miyama Y, Fujii T, Murase K, Takaya H, Kondo F. Hepatoid adenocarcinoma of the lung mimicking metastatic hepatocellular carcinoma. *Autops Case Rep*. 2020;10(2):e2020162. doi:10.4322/acr.2020.162
- Li J, Qi H, Xu B, et al. Genomic profiles of a patient of pulmonary hepatoid adenocarcinoma with high AFP level: a case report. *Front Oncol*. 2019;9:1360. doi:10.3389/fonc.2019.01360
- Arnould L, Drouot F, Fargeot P, et al. Hepatoid adenocarcinoma of the lung: report of a case of an unusual alpha-fetoprotein-producing lung tumor. *Am J Surg Pathol*. 1997;21(9):1113–1118. doi:10.1097/00000478-199709000-00018

26. Hiroshima K, Iyoda A, Toyozaki T, et al. Alpha-fetoprotein-producing lung carcinoma: report of three cases. *Pathol Int.* 2002;52(1):46–53. doi:10.1046/j.1440-1827.2002.01311.x
27. Gavranic T, Park YH. A novel approach using sorafenib in alpha fetoprotein-producing hepatoid adenocarcinoma of the lung. *J Natl Compr Canc Netw.* 2015;13(4):387–91;quiz 391. doi:10.6004/jncn.2015.0054
28. Basse V, Schick U, Guéguen P, et al. A mismatch repair-deficient hepatoid adenocarcinoma of the lung responding to anti-PD-L1 durvalumab therapy despite no PD-L1 expression. *J Thorac Oncol.* 2018;13(7):e120–e122. doi:10.1016/j.jtho.2018.03.004
29. Yoshino I, Hayashi I, Yano T, Takai E, Mizutani K, Ichinose Y. Alpha-fetoprotein-producing adenocarcinoma of the lung. *Lung Cancer.* 1996;15(1):125–130. doi:10.1016/0169-5002(96)00577-6
30. Carlinfante G, Foschini MP, Pasquinelli G, Scotti R, Cavazza A. Hepatoid carcinoma of the lung: a case report with immunohistochemical, ultrastructural and in-situ hybridization findings. *Histopathology.* 2000;37(1):88–89. doi:10.1046/j.1365-2559.2000.00955-5.x
31. Hayashi Y, Takanashi Y, Ohsawa H, Ishii H, Nakatani Y. Hepatoid adenocarcinoma in the lung. *Lung Cancer.* 2002;38(2):211–214. doi:10.1016/s0169-5002(02)00214-3
32. Terracciano LM, Glatz K, Mhawech P, et al. Hepatoid adenocarcinoma with liver metastasis mimicking hepatocellular carcinoma: an immunohistochemical and molecular study of eight cases. *Am J Surg Pathol.* 2003;27(10):1302–1312. doi:10.1097/00000478-200310000-00002
33. Oshiro Y, Takada Y, Enomoto T, Fukao K, Ishikawa S, Iijima T. A resected case of metachronous liver metastasis from lung cancer producing alpha-fetoprotein (AFP) and protein induced by vitamin K absence or antagonist II (PIVKA-II). *Hepatogastroenterology.* 2004;51(58):1144–1147.
34. Wu Z, Upadhyaya M, Zhu H, Qiao Z, Chen K, Miao F. Hepatoid adenocarcinoma: computed tomographic imaging findings with histopathologic correlation in 6 cases. *J Comput Assist Tomogr.* 2007;31(6):846–852. doi:10.1097/RCT.0b013e318038f6dd
35. Kishimoto T, Yano T, Hiroshima K, Inayama Y, Kawachi K, Nakatani Y. A case of *-fetoprotein-producing pulmonary carcinoma with restricted expression of hepatocyte nuclear factor-4* in hepatoid foci: a case report with studies of previous cases. *Hum Pathol.* 2008;39(7):1115–1120. doi:10.1016/j.humpath.2007.12.013
36. Kitada M, Ozawa K, Sato K, et al. Alpha-fetoprotein-producing primary lung carcinoma: a case report. *World J Surg Oncol.* 2011;9:47. doi:10.1186/1477-7819-9-47
37. Mokrim M, Belbaraka R, Allaoui M, et al. Hepatoid adenocarcinoma of the lung: a case report and literature review. *J Gastrointest Cancer.* 2012;43(Suppl 1):S125–7. doi:10.1007/s12029-011-9318-5
38. Khozin S, Roth MJ, Rajan A, et al. Hepatoid carcinoma of the lung with anaplastic lymphoma kinase gene rearrangement. *J Thorac Oncol.* 2012;7(11):e29–31. doi:10.1097/JTO.0b013e3182697a23
39. Lin SF, Hsu WH, Chou TY. Primary pulmonary hepatoid carcinoma: report of a case and review of the literature. *Kaohsiung J Med Sci.* 2013;29(9):512–516. doi:10.1016/j.kjms.2013.01.007
40. Cavalcante LB, Felipe-Silva A, de Campos FPF, Martinez J. Hepatoid adenocarcinoma of the lung. *Autops Case Rep.* 2013;3(1):5–14. doi:10.4322/acr.2013.002
41. Che YQ, Wang S, Luo Y, Wang JB, Wang LH. Hepatoid adenocarcinoma of the lung: presenting mediastinal metastasis without transfer to the liver. *Oncol Lett.* 2014;8(1):105–110. doi:10.3892/ol.2014.2064
42. Shaib W, Sharma R, Mosunjac M, Farris AB, El Rayes B. Hepatoid adenocarcinoma of the lung: a case report and review of the literature. *J Gastrointest Cancer.* 2014;45(Suppl 1):99–102. doi:10.1007/s12029-013-9558-7
43. Sun JN, Zhang BL, Li LK, Yu HY, Wang B. Hepatoid adenocarcinoma of the lung without production of α -fetoprotein: a case report and review of the literature. *Oncol Lett.* 2016;12(1):189–194. doi:10.3892/ol.2016.4559
44. Qian GQ, Yin FY, Li GX, Chu JG. Hepatoid adenocarcinoma of the lung. *Qjm.* 2016;109(9):619–620. doi:10.1093/qjmed/hcw107
45. Wang S, Li M, Chen H, Li J, Zeng Q. FDG PET/CT in hepatoid adenocarcinoma of the lung. *Clin Nucl Med.* 2016;41(7):e340–1. doi:10.1097/rlu.0000000000001231
46. Valle L, Thomas J, Kim C, et al. Hepatoid adenocarcinoma of the lung metastasizing to the tonsil. *Mol Clin Oncol.* 2017;6(5):705–707. doi:10.3892/mco.2017.1215
47. Ayub A, Nunez Lopez O, Booth A, Okereke I. Pulmonary hepatoid adenocarcinoma. *J Thorac Cardiovasc Surg.* 2019;158(4):e139–e140. doi:10.1016/j.jtcvs.2019.06.023
48. Kuan K, Khader SN, El Hussein S. Hepatoid adenocarcinoma of the lung. *Diagn Cytopathol.* 2019;47(8):831–833. doi:10.1002/dc.24195
49. Wang C, Xu G, Wu G, et al. Hepatoid adenocarcinoma of the lung metastasizing to the gingiva. *Onco Targets Ther.* 2019;12:8765–8768. doi:10.2147/ott.S222974
50. Shi YF, Lu JG, Yang QM, et al. Primary hepatoid adenocarcinoma of the lung in Yungui Plateau, China: a case report. *World J Clin Cases.* 2019;7(13):1711–1716. doi:10.12998/wjcc.v7.i13.1711
51. Wang W, Li G. Radiotherapy of pulmonary hepatoid adenocarcinoma with intrahepatic hemangioma: a case report. *Onco Targets Ther.* 2020;13:11947–11955. doi:10.2147/ott.S275340
52. Muroyama Y, Tamiya H, Tanaka G, et al. Alpha-fetoprotein-producing lung hepatoid adenocarcinoma with brain metastasis treated with S-1. *Case Rep Oncol.* 2020;13(3):1552–1559. doi:10.1159/000511763
53. Tonyali O, Gonullu O, Ozturk MA, Kosif A, Civi OG. Hepatoid adenocarcinoma of the lung and the review of the literature. *J Oncol Pharm Pract.* 2020;26(6):1505–1510. doi:10.1177/1078155220903360
54. Schabath MB, Cote ML. Cancer progress and priorities: lung cancer. *Cancer Epidemiol Biomarkers Prev.* 2019;28(10):1563–1579. doi:10.1158/1055-9965.Epi-19-0221
55. Bray F, Ferlay J, Soerjomataram I, Siegel RL, Torre LA, Jemal A. Global cancer statistics 2018: GLOBOCAN estimates of incidence and mortality worldwide for 36 cancers in 185 countries. *CA Cancer J Clin.* 2018;68(6):394–424. doi:10.3322/caac.21492
56. Corlin R, Tompkins R. Serum alpha-fetoglobulin in a patient with hepatic metastasis from brobhogenic carcinoma. *Am J Dig Dis.* 1972;17:533–535. doi:10.1007/BF02231210
57. Zhou K, Wang A, Ao S, et al. The prognosis of hepatoid adenocarcinoma of the stomach: a propensity score-based analysis. *BMC Cancer.* 2020;20(1):671. doi:10.1186/s12885-020-07031-9
58. Hou Z, Xie J, Zhang L, Dai G, Chen Y, He L. Hepatoid adenocarcinoma of the lung: a systematic review of the literature from 1981 to 2020. *Front Oncol.* 2021;11:702216. doi:10.3389/fonc.2021.702216

59. Sun H, Li X, Zhang J, Liu Y. Clinicopathological features and genomic profiles of hepatoid adenocarcinoma of the lung: report of four cases. *Pathol Res Pract*. 2022;229:153652. doi:10.1016/j.prp.2021.153652
60. Yin H, Hu Y, Xiu Y, Luo R, Shi H. A rare case of primary endometrial hepatoid adenocarcinoma on 18F-FDG PET/CT. *Clin Nucl Med*. 2019;44(7):e425–e427. doi:10.1097/rlu.00000000000002538
61. Deng X, Jin Y, Yang W, et al. An adrenal hepatoid adenocarcinoma with left renal vein thrombosis extending into the inferior vena cava. *Urol J*. 2019;16(5):511–514. doi:10.22037/uj.v0i0.5250
62. Lin J, Cao Y, Yu L, Lin L. Non- α -fetoprotein-producing adrenal hepatoid adenocarcinoma: a case report and literature review. *Medicine*. 2018;97(39):e12336. doi:10.1097/md.00000000000012336
63. Szklarczyk D, Gable AL, Lyon D, et al. STRING v11: protein-protein association networks with increased coverage, supporting functional discovery in genome-wide experimental datasets. *Nucleic Acids Res*. 2019;47(D1):D607–d613. doi:10.1093/nar/gky1131
64. Franz M, Rodriguez H, Lopes C, et al. GeneMANIA update 2018. *Nucleic Acids Res*. 2018;46(W1):W60–w64. doi:10.1093/nar/gky311
65. Han H, Cho JW, Lee S, et al. TRRUST v2: an expanded reference database of human and mouse transcriptional regulatory interactions. *Nucleic Acids Res*. 2018;46(D1):D380–d386. doi:10.1093/nar/gkx1013
66. Chen Z, Zhang L, Huang J, et al. Targeted-gene sequencing and bioinformatics analysis of patients with pancreatic mucoid adenocarcinoma: a case report and literature review. *Onco Targets Ther*. 2021;14:3567–3581. doi:10.2147/ott.S305248
67. Tang Z, Kang B, Li C, Chen T, Zhang Z. GEPIA2: an enhanced web server for large-scale expression profiling and interactive analysis. *Nucleic Acids Res*. 2019;47(W1):W556–w560. doi:10.1093/nar/gkz430
68. Yang W, Soares J, Greninger P, et al. Genomics of Drug Sensitivity in Cancer (GDSC): a resource for therapeutic biomarker discovery in cancer cells. *Nucleic Acids Res*. 2013;41(Databaseissue):D955–61. doi:10.1093/nar/gks1111
69. Ye L, Mesbah Ardakani N, Thomas C, et al. Detection of low-level EGFR c.2369 C > T (p.Thr790Met) resistance mutation in pre-treatment non-small cell lung carcinomas harboring activating EGFR mutations and correlation with clinical outcomes. *Pathol Oncol Res*. 2020;26(4):2371–2379. doi:10.1007/s12253-020-00833-z
70. Simone G, Mangia A, Malfettone A, et al. Chromogenic in situ hybridization to detect EGFR gene copy number in cell blocks from fine-needle aspirates of non small cell lung carcinomas and lung metastases from colo-rectal cancer. *J Exp Clin Cancer Res*. 2010;29(1):125. doi:10.1186/1756-9966-29-125
71. Yang Z, Liang SQ, Saliakoura M, et al. Synergistic effects of FGFR1 and PLK1 inhibitors target a metabolic liability in KRAS-mutant cancer. *EMBO Mol Med*. 2021;e13193. doi:10.15252/emmm.202013193
72. Patsoukis N, Brown J, Petkova V, Liu F, Li L, Boussiotis VA. Selective effects of PD-1 on Akt and Ras pathways regulate molecular components of the cell cycle and inhibit T cell proliferation. *Sci Signal*. 2012;5(230):ra46. doi:10.1126/scisignal.2002796

OncoTargets and Therapy

Dovepress

Publish your work in this journal

OncoTargets and Therapy is an international, peer-reviewed, open access journal focusing on the pathological basis of all cancers, potential targets for therapy and treatment protocols employed to improve the management of cancer patients. The journal also focuses on the impact of management programs and new therapeutic agents and protocols on patient perspectives such as quality of life, adherence and satisfaction. The manuscript management system is completely online and includes a very quick and fair peer-review system, which is all easy to use. Visit <http://www.dovepress.com/testimonials.php> to read real quotes from published authors.

Submit your manuscript here: <https://www.dovepress.com/oncotargets-and-therapy-journal>